

Date: 09.08.2025; 1404/05/18

Patient's Name:

Responsible Physician: Dr.Sarebani

Patient presentation:

67 Y/O woman with Multiple masses in the left breast; ulcerated skin lesion at the 4 o'clock position.

Axilla: Clinically positive.

CNB: Invasive ductal carcinoma (IDC).

TNBC Ki67:15-20%.

Started on neoadjuvant chemotherapy.

Current status: After 3 cycles, the tumor has progressed.

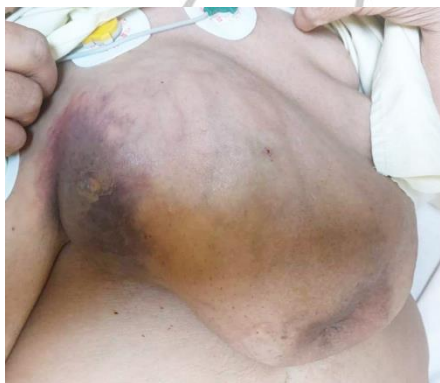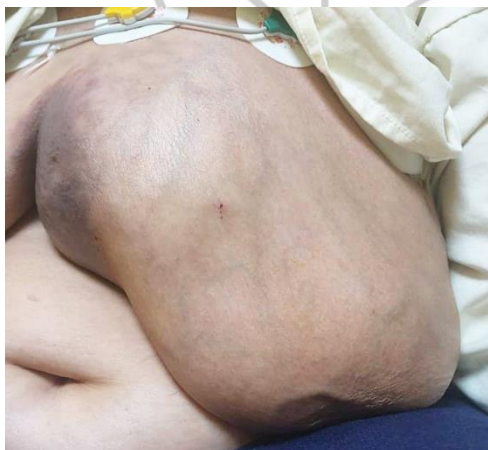

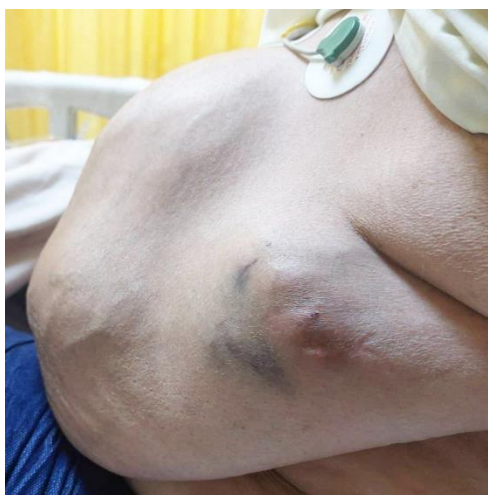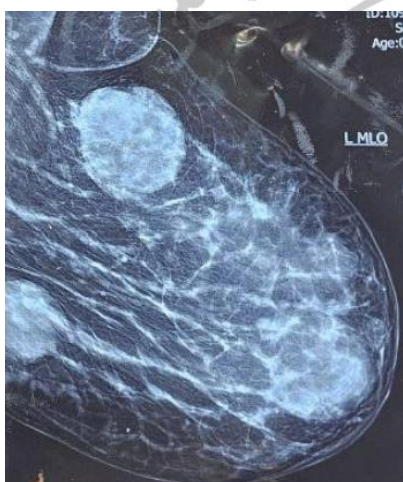

Question:
Surgical intervention?

Recommended plan:
Proceed to surgery.