

Date: 09.08.2025; 1404/05/18

Patient's Name: Y.A

Responsible Physician: Dr.Esfandbod

Patient presentation:

66 Y/O woman with left breast cancer: clinical T4 N1

ER: 25% ER: 15% HER2: negative

Ki67: 12%

Underwent PET CT

Suspicious lesion in LLL and Femoral neck

PET:

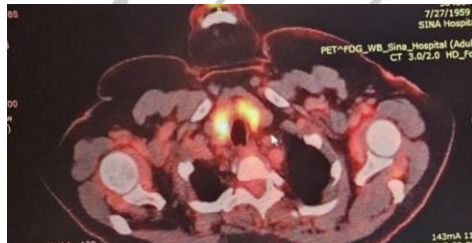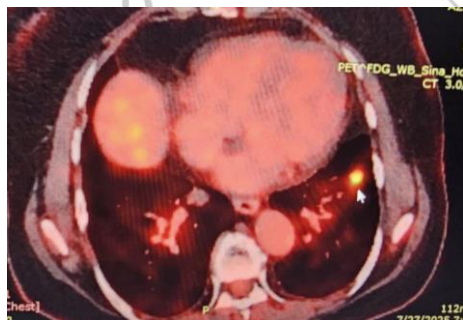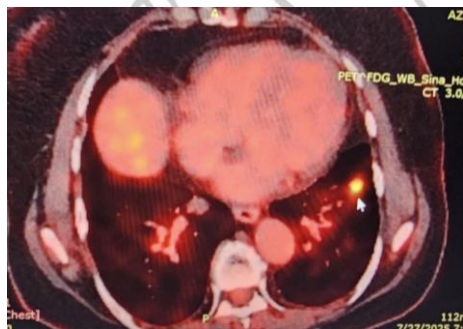

Question:

PET review

What's next?

Recommended plan:

Pulmonary biopsy + thyroid lesion biopsy.

