

Date: 09.08.2025; 1404/05/18

Patient's Name: N.A

Responsible Physician: Dr.Elahi

Patient presentation:

44 Y/O female, FH Neg

Lt Breast cancer T4?, N3, M1

PE: Lt huge mass with deep fixation, Axillary & Supraclavicular LAP

CNBx: Lt IDC, ER 90%, Her2 neg, Ki67 25%

PET CT: Multiple bone mets, several thoracic LN, several muscular lesions

Chest CT: Lt LUL 5 mm nodule

Chemotherapy has started





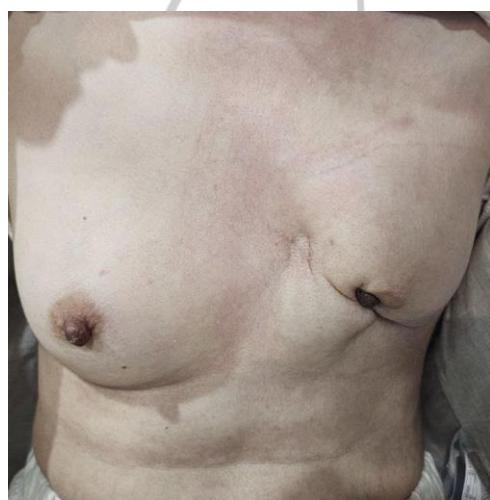

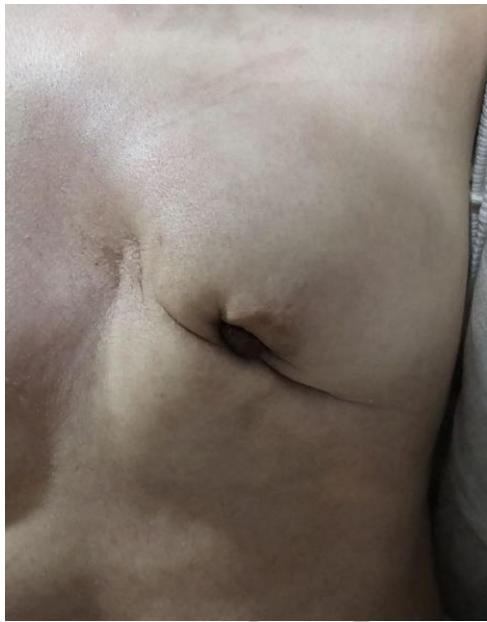

تحقيقات بيمار

Question:

Are there any indications for surgery?

Muscular lesions in PET CT?

Recommended plan:

Continue systemic therapy and ultrasonography for liver lesion.

Breast Disease Research Center