

**Date: 26.07.2025; 1404/05/04**

**Patient's Name: SH.M**

**Responsible Physician: Dr.Mehrizi**

**Patient presentation:**

57 Y/O woman with right breast Inflammatory breast cancer

CNB: IDC ER: 70% PR: 60%

HER2: +++ Ki67:40%

**LN:** involved

WBBS: nl

In her CT scans she has 2 liver mets: 2mm in Seg 8 and 9mm in Seg 7  
And 4 suspicious pulmonary nodules



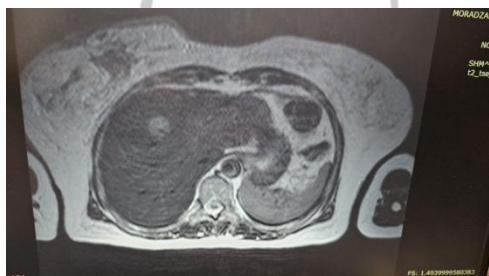

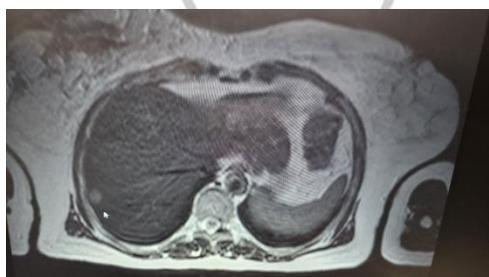

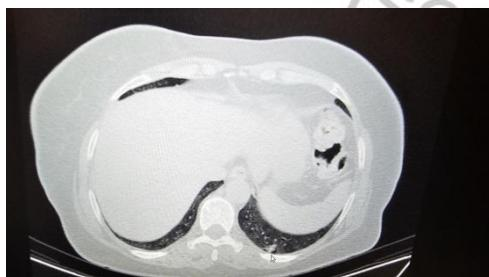

**Question:**

What is her plan regarding primary site?

**Recommended plan:**

She is a candidate for primary site resection due to IBC.

Biopsy liver lesions if possible.

Continue chemo after surgery and follow the patient with CT or PET scans.

