

Date: 26.07.2025; 1404/05/04

Patient's Name: N.M

Responsible Physician: Dr.Esfandbod

Patient presentation:

47 Y/O left breast cancer

History of pancreatic cancer in her mother

CNB: Invasive Lobular Carcinoma G1

ER: 70% PR: 60% HER2: Negative

Ki67: 3%

LN FNA: involved

Underwent neoadjuvant chemotherapy and subsequently surgery:

1402/ 03:

Modified radical mastectomy + oophorectomy

In her follow up she has increases in CA15-3 levels

Underwent PET-CT scan:

Paracaval LN was involved 1*1.5 cm

PET review: 2-3 inflammatory lesions in RT paracaval



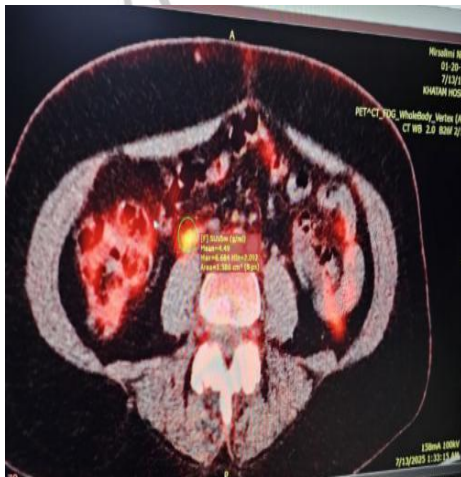

Question:

What is the next step?

Recommended plan:

Abdominopelvic CT scan with and without IV contrast 3 months later

And patient Follow-up with upper endoscopy and colonoscopy + PET CT + Genetic testing.