

**Date:** 02.08.2025; 1404/05/11

**Patient's Name:** A.A

**Responsible Physician:** Dr.Mohagheghi

**Patient presentation:**

69 Y/O woman Known case of CHF  
With coarse microcalcification of left breast 12 oc underwent VAB  
LCIS with negative E-cadherin  
Linear calcification in right breast underwent VAB: DCIS (ER negative)

**MRI Review:** normal



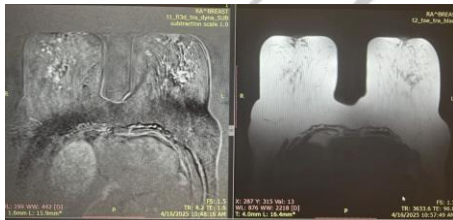

**Question:**

MRI review and surgical plan?

**Recommended plan:**

Bilateral lumpectomy.