

Date: 26.07.2025; 1404/05/04

Patient's Name: M.N

Responsible Physician: Dr.Omranipour

Patient presentation:

48 Y/O woman

1399:

Left breast cancer IDC

ER: 80% PR: 70% HER2:+++ Ki67:30%

Under went Left MRM

After 2 years:

Multiple bone mets

She is now under TDM1

Now she presented with right breast mass:

IDC G2

ER: 80% PR: 50% HER2: neg Ki67:20%

Abdominal MRI shows: 25mm mass in segment 6 of liver suggesting metastasis





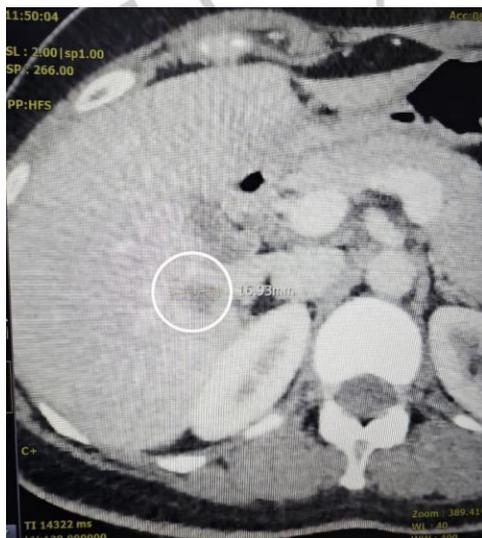

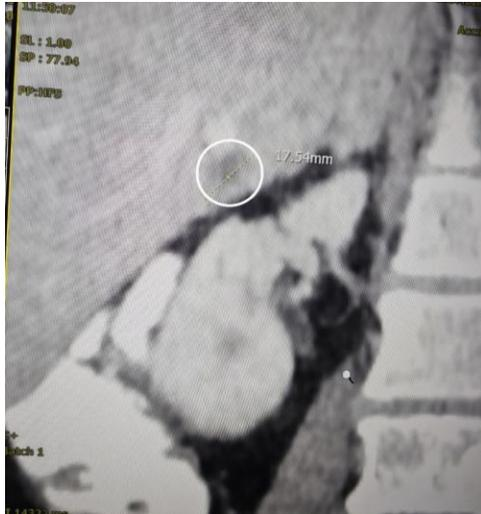

Question:
Surgical intervention?

Recommended plan:
She is a candidate for BCS or mastectomy + liver metastasectomy.

مركز بحوث امراض الثدي
Breast Disease Research Center