

Date: 07.02.2026; 1404/11/18

Patient's Name: S.B

Responsible Physician: Dr. Mohaghegh

Patient presentation:

28 Y/O female with positive history of breast cancer in mother (49 y/o)
U/S: right breast, 10 O'clock, 10*8mm (B4c), IDC, ER: 90%, PR: 70%, HER-2: +2, Ki67:25%

MRI: Rt, 10 O'clock, 28*21*23mm, UOQ, far zone + suspicious internal mammary node.



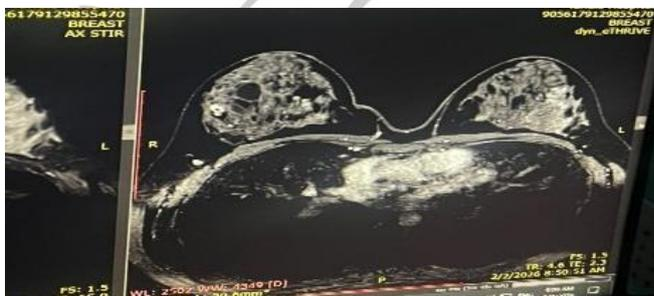

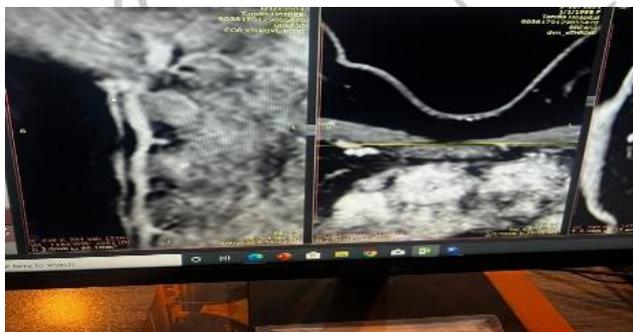

Question:

What is the treatment plan?

Recommended plan:

MDT recommended to perform targeted U/S of right breast+ FISH test+ internal mammary node biopsy.