

Date: 07.02.2026; 1404/11/18

Patient's Name: H.R

Responsible Physician: Dr. Zahra Mousavi

Patient presentation:

70 Y/O female with history of Lt breast cancer who underwent mastectomy and CRT 21 years ago.

CA15-3:144, CA125: 1285, CEA: 3.2

1404/05: increased thickness of endometrial layer + 98*83 left ovary lesion

Endometrial pipelle: high grade serous carcinoma

1404/08: MRI: Lt ovary mass+ paraaortic and inguinal LAP
MG: B0

U/S: Rt breast: 11*3 mm mass+ NL axilla

IDC, triple negative, Ki67:40%

Normal upper GI endoscopy and colonoscopy



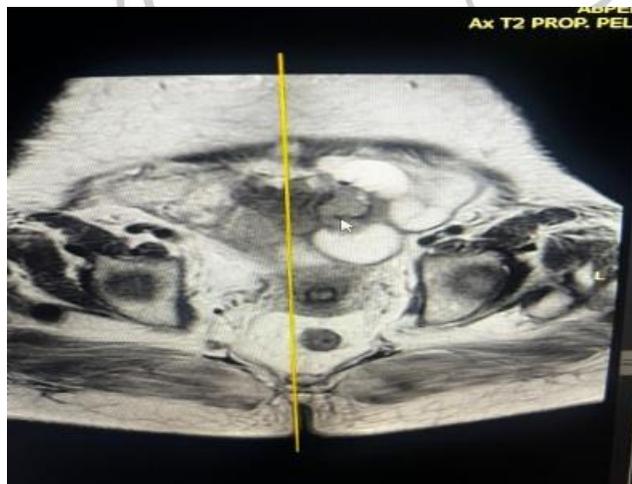

Question:

What is the treatment plan?

Recommended plan:

It is recommended to perform NACT and if it leads to proper response TAH+BSO and breast surgery should be followed.