

Date: 31.01.2026; 1404/11/11

Patient's Name: A.T

Responsible Physician: Dr. Mohammadi Zavi

Patient presentation:

38 Y/O female with history of Lt BC last years who underwent BCS+ALND and adjuvant CRT.

During F/U a skin lesion appeared near surgical incision biopsy showed IDC, ER+, PR+, HER2:+3, Ki67:30%,

PET scan: soft tissue lesion in the medial aspect of left breast involving the skin (SUVmax: 22.15) + small lesion inferior to the mentioned lesion (SUVmax: 3) +

Right axillary LN (SUVmax: 10.9) +2 small LN in Rt axillary (SUVmax: 1.46)

FNA from RT lymph node: positive

Chemotherapy was given



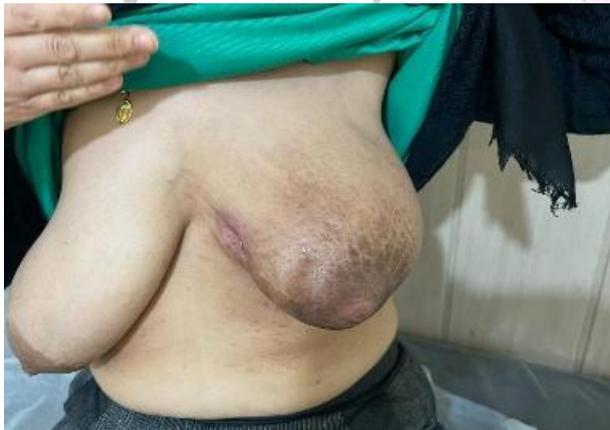

Question:

What is the treatment plan?

Recommended plan:

The MDT recommended performing left mastectomy and investigation of left axilla during surgery. Lymphoscintigraphy of right axilla then decide for dissection.