

Date: 30.08.2025; 1404/06/08

Patient's Name:

Responsible Physician: Dr.Esfandbod

Patient presentation:

27 Y/O woman with locally advance left breast cancer underwent neoadjuvant chemotherapy and partial mastectomy + SLNB after that and XRT Under palbociclib
Pneumonitis due to palbociclib



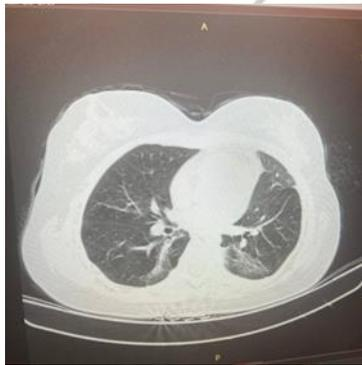

After treatment with cortico steroids



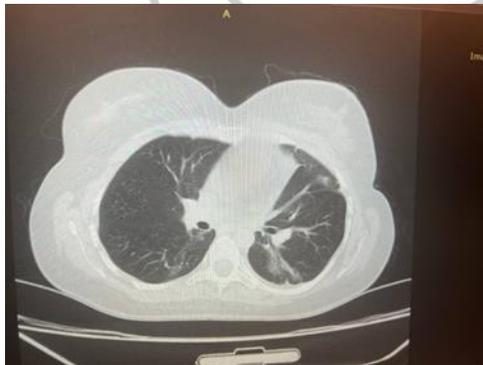

Question:

Ct review

+ Next step?

Recommended plan:

Continue treatment of breast cancer without palbo