

**Date: 30.08.2025; 1404/06/08**

**Patient's Name: KH.A**

**Responsible Physician: Dr.Esfandbod**

**Patient presentation:**

57 Y/O woman

**11 year ago:** right breast cancer

Now she presented with right Orbit mass and left breast mass:



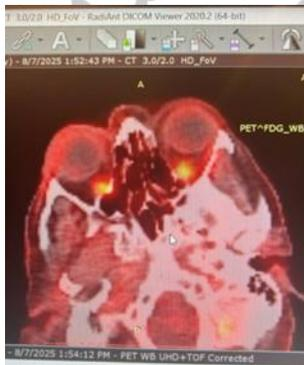

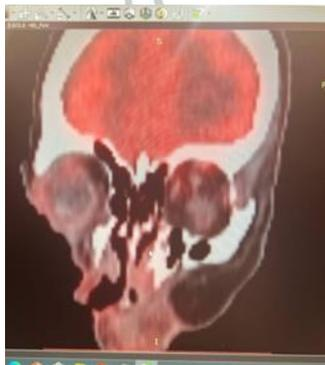

**Question:**  
PET Review?

**Recommended plan:**  
No uptake in orbit  
Suggestion: Orbital MRI