

Date: 27.09.2025; 1404/07/05

Patient's Name:

Responsible Physician: Dr.Esfandbod

Patient presentation:

55 Y/O woman with right breast cancer
TNBC 38%

Underwent neoadjuvant chemotherapy

And surgery afterwards and after that she underwent Xeloda

Because of bone pain a whole body bone scan was performed: uptake in left iliac



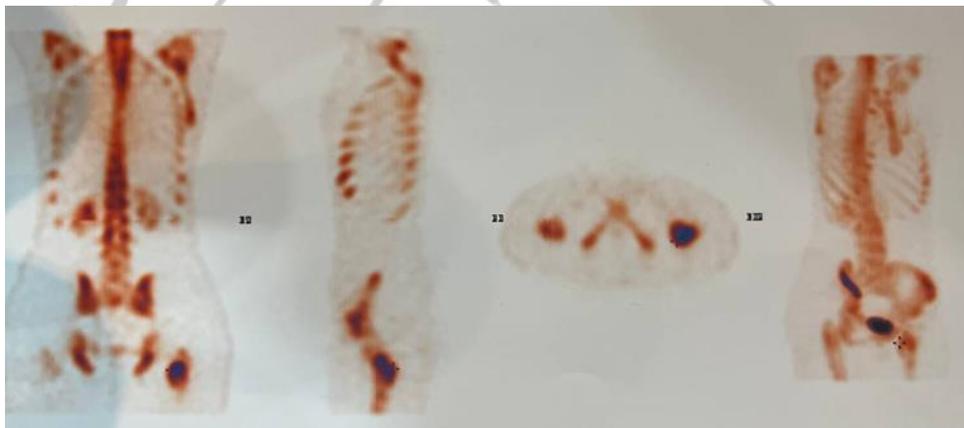

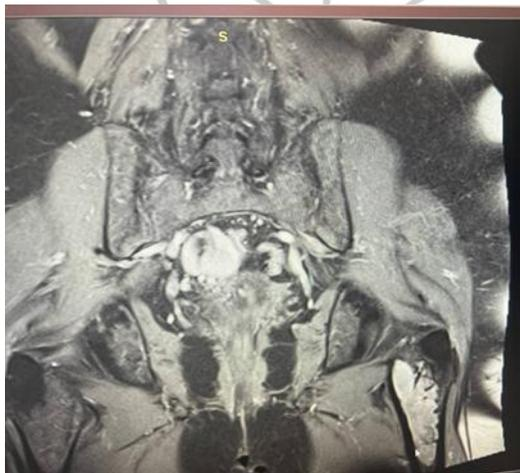

Question:

Imaging review and decision making

Recommended plan:
Orthopedic consult

