

**Date: 04.10.2025; 1404/07/12**

**Patient's Name: F.M**

**Responsible Physician: Dr.Bahar**

**Patient presentation:**

45 Y/O woman with right breast cancer and Positive Breast cancer history in grandmother and aunt (under 50 Y/O)

IDC 9mm

ER: 10% PR: 10% HER2:- Ki67:40%



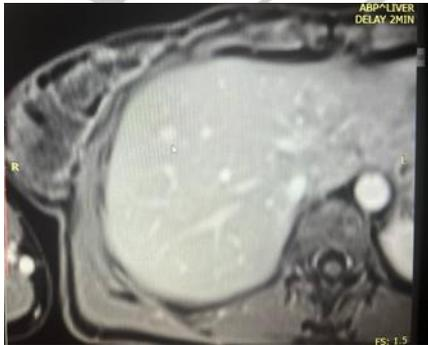

**Question:**

Liver lesions review in MRI?

**Recommended plan:**

Liver lesions are small and possibly hemangioma Follow up is recommended.