

Date: 06.09.2025; 1404/06/15

Patient's Name: M.M

Responsible Physician: Dr.Esfandbod

Patient presentation:

67 Y/O woman known case of IDC (luminal B) 4 years ago
Underwent BCS+ SLNB and Adjuvant chemotherapy and XRT afterwards.

1403:

Bone metastases (Denovo) underwent XRT of Scapula and palbociclib and Zometa



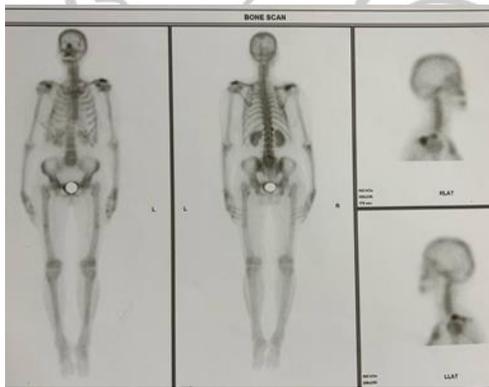

Now she has an unhealing ulcer with exposed Bone in right scapula





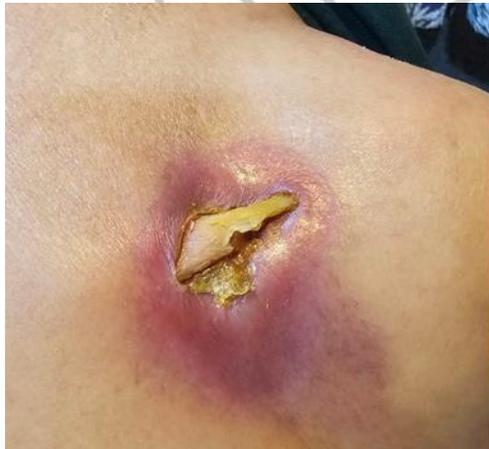

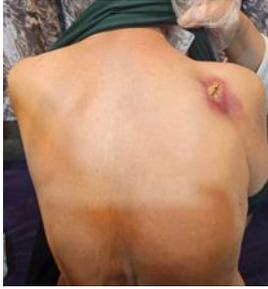

Question:

What is the next step?

Recommended plan:

Surgical wedge excision + latissimus dorsi flap

