

**Date: 27.09.2025; 1404/07/05**

**Patient's Name:**

**Responsible Physician: Dr.Esfandbod**

**Patient presentation:**

45 Y/O woman with left breast cancer IDC

ER: 10% PR: - HER2:++ Ki67: 60%

Node+

Left breast mass



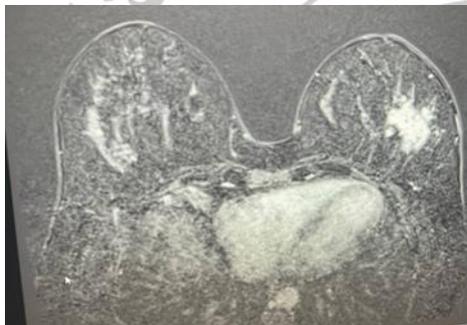

**Axillary LN:**



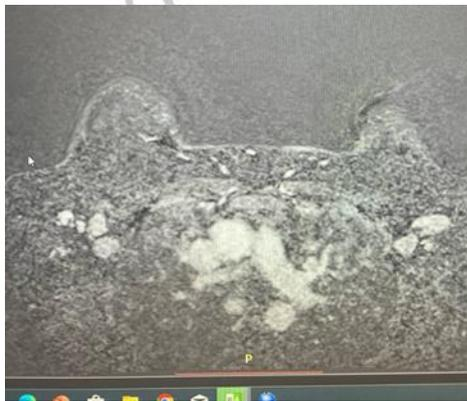

In PET CT scans uptake in left breast mass and bilateral axilla:





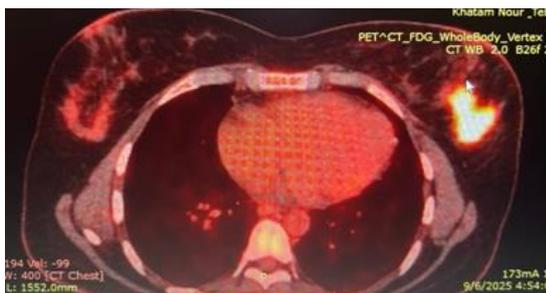

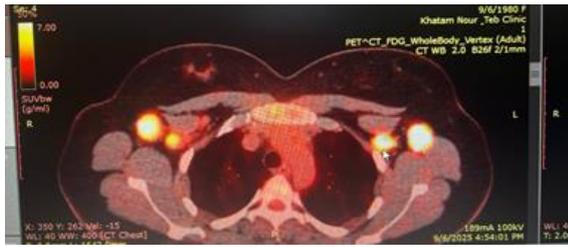

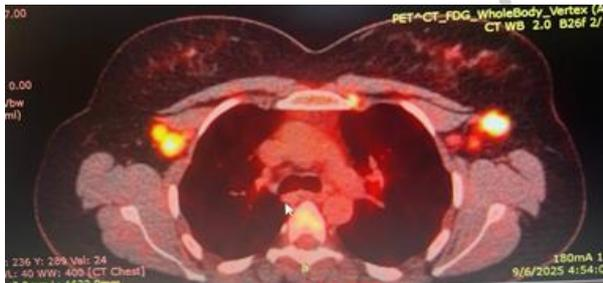

**Question:**

What is the next course of action?

**Recommended plan:**

Right axillary LN excision.

مركز بحوث ودراسات  
Breast Disease Research Center