

Date: 27.09.2025; 1404/07/05

Patient's Name: G.H

Responsible Physician: Dr.Esfandbod

Patient presentation:

58 Y/O woman with left breast cancer (neglected)

IDC

PR: + ER- Ki67: 25% HER2+++



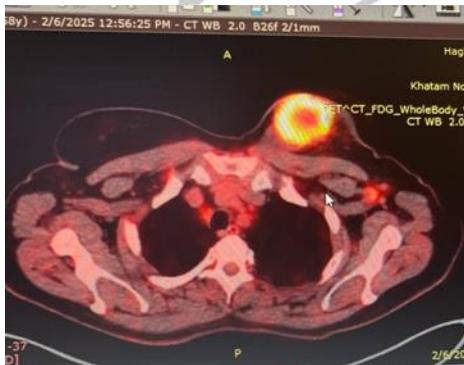

Lung mets:



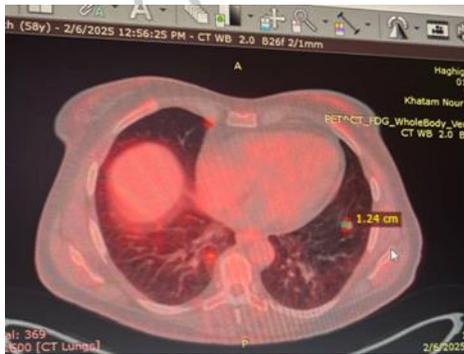

Bone mets:



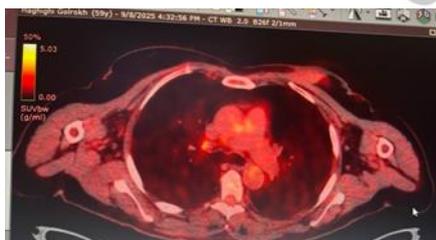

She underwent systemic therapy. After treatment her lung metastases are fibrotic and her bone metastases is sclerotic (partial response to treatment)



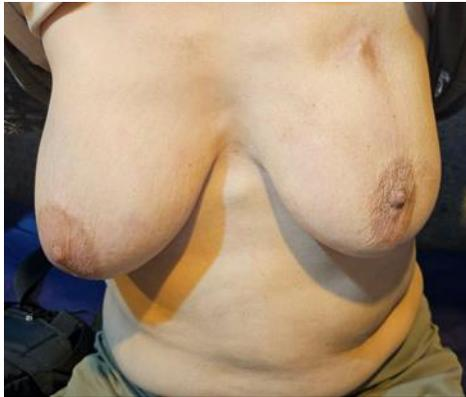

Question:

Primary site surgery?

Recommended plan:

She is a candidate for primary site surgery.

مركز بحوث ودراسات امراض الثدي
Breast Disease Research Center