

Date: 30.08.2025; 1404/06/08

Patient's Name: H.D

Responsible Physician: Dr.Mohagheghi

Patient presentation:

72 Y/O woman with bilateral breast mass

Right mass: IDC+ Mucinous

Left Mass: IDC

Luminal B



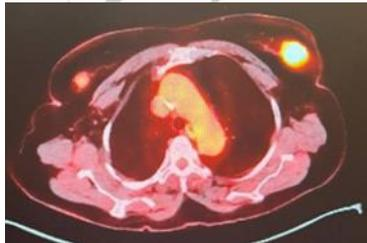

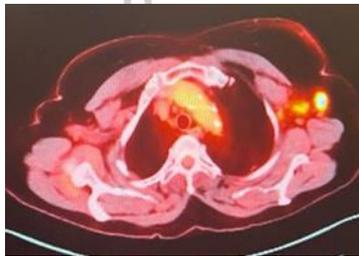

Question:

What is the course of action?

Recommended plan:

Bilateral surgery