

**Date: 30.08.2025; 1404/06/08**

**Patient's Name: F.K**

**Responsible Physician: Dr.Mousavi**

**Patient presentation:**

43 Y/O woman with left breast cancer (34mm) +LAP

ER: 20% PR:5% HER2:+++ Ki67:25%

Underwent neoadjuvant chemotherapy and BCS afterwards

In permanent pathology

Only DCIS

Superior margin very close just not touched ink

LN: 0/8

**Question:**

Margin re excision?

**Recommended plan:**



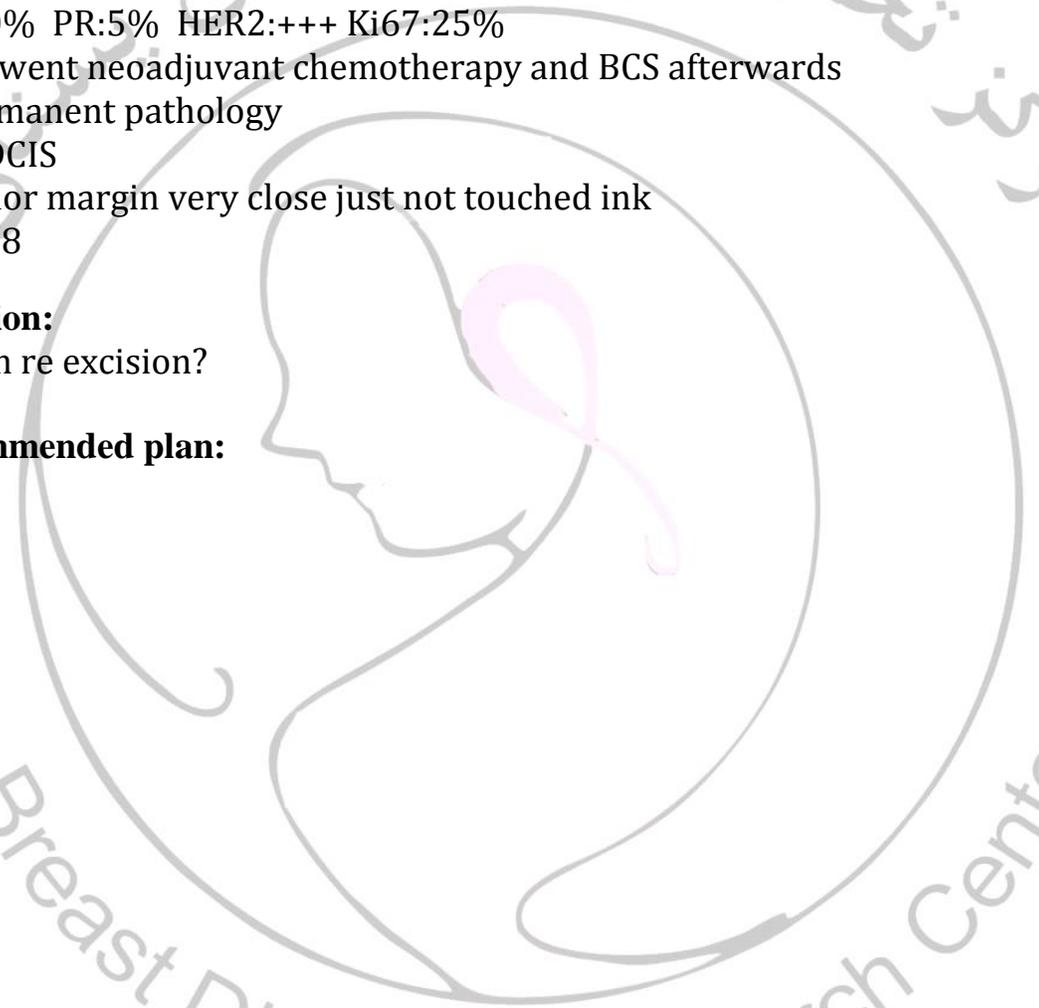

Breast Disease Research Center