

Date: 06.09.2025; 1404/06/15

Patient's Name: M.P

Responsible Physician: Dr.Sarkardeh

Patient presentation:

21 Y/O woman with mass feeling and bloody discharge in both breast+ multiple intraductal masses in imaging

1396:

Left side Ex. Bx: IDP

Recently underwent VAB of both

Breasts: IDP

Bloody discharge persists from both breasts



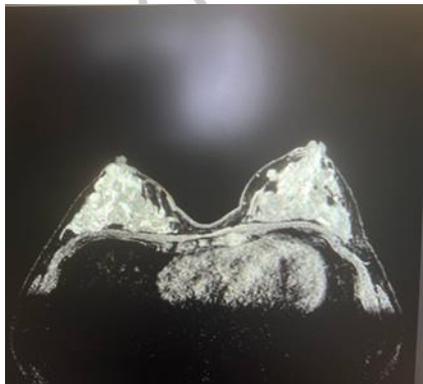

Disease Research Center



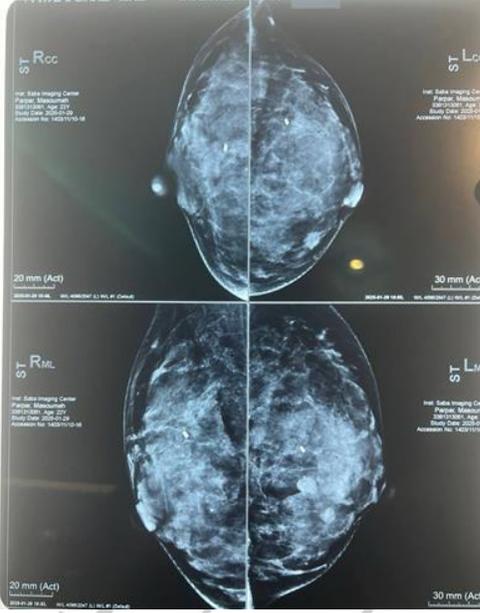

مركز تحقيقات بيما

Question:

What is the next step?

Recommended plan:

Close follow up.

Breast Disease Research Center