

**Date: 30.08.2025; 1404/06/08**

**Patient's Name:**

**Responsible Physician: Dr.Farazmand**

**Patient presentation:**

Premenopausal Woman with metastatic breast cancer since 1399  
In recent workup her bone mets has no uptake but she has a 2.2 cm mass in breast and axillary LAP

**Question:**

Is she a candidate for surgery?

**Recommended plan:**

The preferred course of action is Surgery:

BCS+ Excision of palpable LN

No XRT is needed



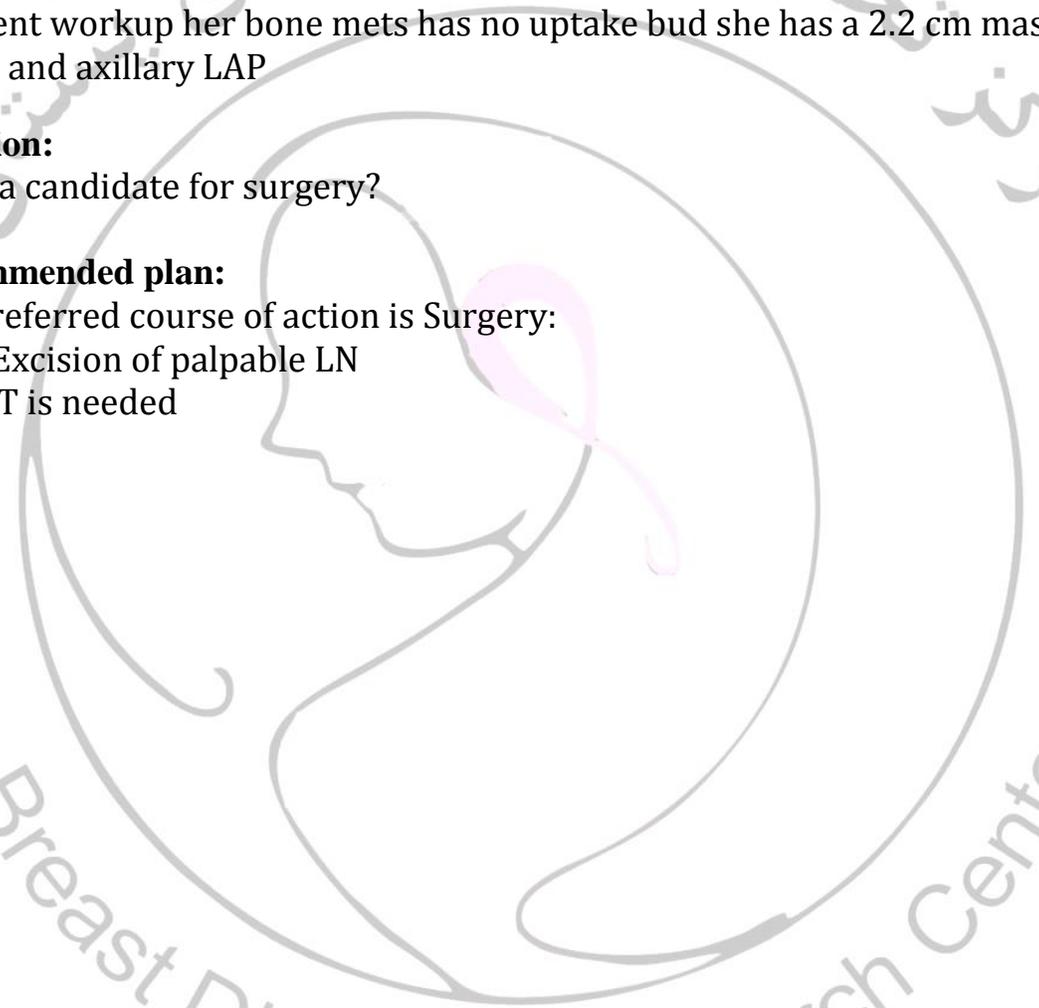

Breast Disease Research Center