

Date: 16.08.2025; 1404/05/25

Patient's Name: F.A

Responsible Physician: Dr.Tavakol

Patient presentation:

52 Y/O woman
Left Breast Cancer,
18mm (US)
ER+/PR+/Her2 +/ki67 30%, Mucinous features.
PMH: SLE/DM/HTN/hypothyroid



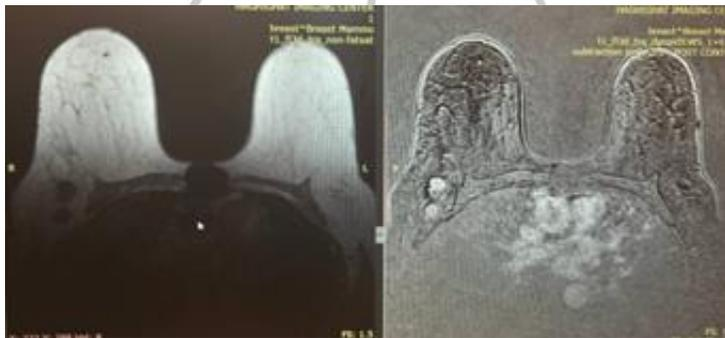

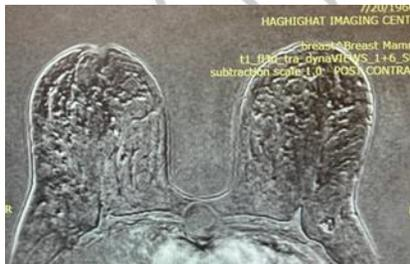

Question:
NACT? Or upfront surgery?

Recommended plan:
IHC of Axilla
Target sonography for second lesion of breast