

Date: 06.09.2025; 1404/06/15

Patient's Name: T.B

Responsible Physician: Dr. Omranipour

Patient presentation:

Follow-up case:

66 Y/O woman with history of bilateral mastectomy + right side ALND and left SLNB (1395)

She underwent adjuvant chemotherapy and radiation therapy

1403:

Mass and skin ulcer in left mastectomy bed

BX: Well-differentiated angiosarcoma

Mass excision and reconstruction with latissimus dorsi flap

1404:

Recurrent mass in lower part of previous flap

CNB: angiosarcoma epithelioid type

MDT results:

Wide local excision+ excision of pleural mass + adjuvant XRT

Before surgery her pleural lesion was reevaluated and radiologic report was benign cystic lesion

She underwent WLE of mass and was referred for XRT

In her before XRT evaluation she has multiple lung nodules suspicious of lung mets

Previous CT:



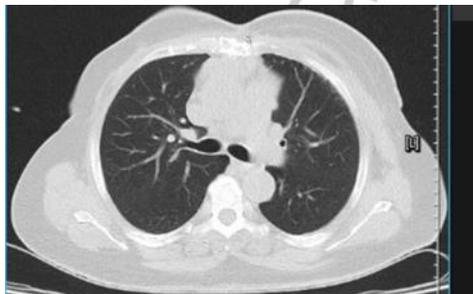

Surgery:



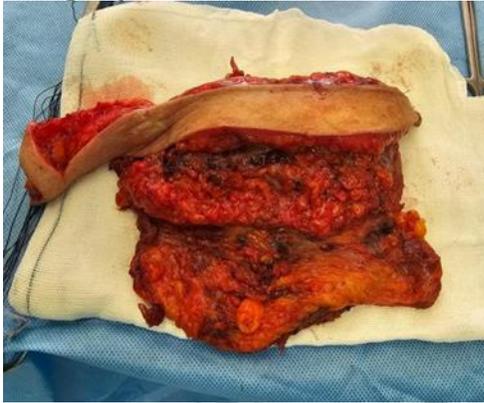

Pathology:

High grade angiosarcoma

After surgery 1404/06/08:



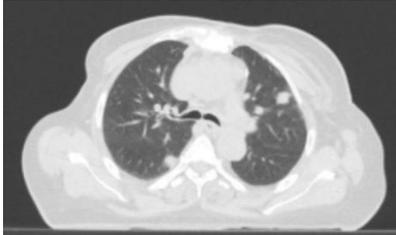

Question:

Ct scans review and systemic TX options and decisions on XRT

Recommended plan:

Chemotherapy is recommended.