

Date: 20.09.2025; 1404/06/29

Patient's Name: M.V

Responsible Physician: Dr.Jalaiefar

Patient presentation:

48 Y/O woman with moderately differentiated colon adenocarcinoma + multiple liver metastases underwent chemotherapy. During chemotherapy she presented with breast mass

CNB: mucinous carcinoma

ER+ PR+ HER2- Ki6720%

3 liver mets:



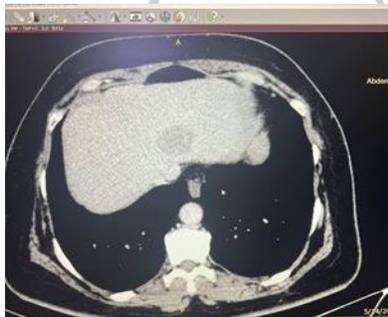

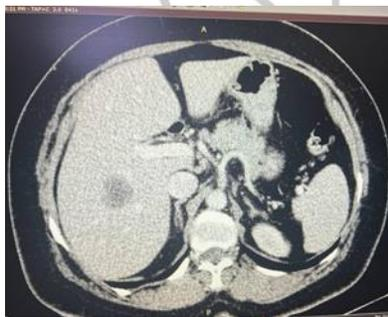

Disease Research Center



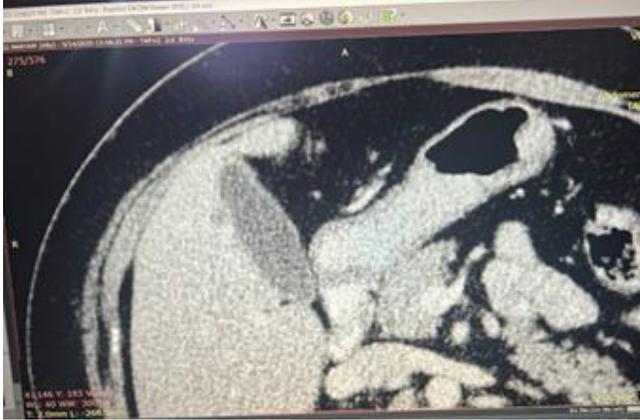

Axillary node:



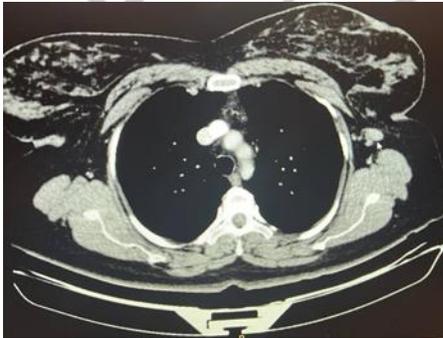

Sigmoid mass:



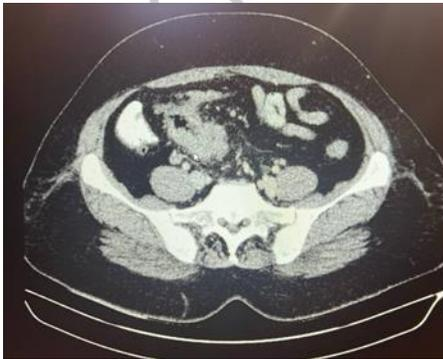

مركز تحقيقات
Disease Research Center



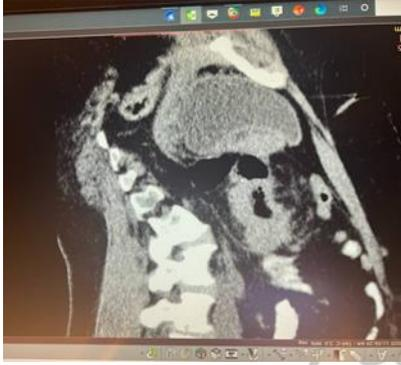

Question:

What is the next step?

Recommended plan:

Proceed to colon cancer surgery + Liver MRI+AI

مركز بحوث امراض الثدي
Breast Disease Research Center