

Date: 27.09.2025; 1404/07/05

Patient's Name: S.B

Responsible Physician: Dr.Z.Mousavi

Patient presentation:

60 Y/O woman Left breast lesion

VAB: DCIS

Underwent BCT--> permanent

Pathology:

DCIS size 3.6 cm (high grade)

Margins:

Medial margin: just not touched by ink

Superficial margin: just not touched by ink

Medial margin re excision: at least 3 foci of high grade DCIS very close to margin (not touched by ink)

Lateral margin re excision:

One foci of DCIS 5mm distance to margin

Amorph micro-calcification in mammography



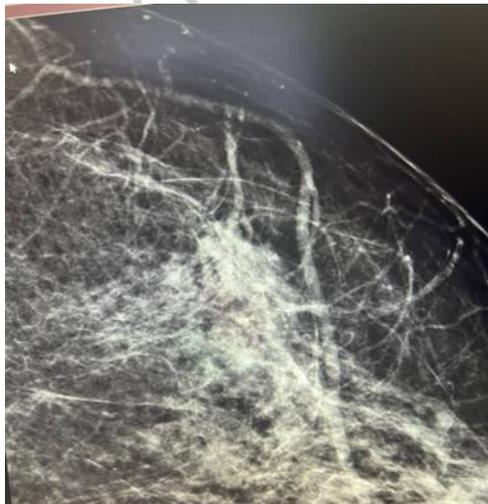

Question:

What is the next step?

Recommended plan:

She is a candidate for margin re-excision.

مرکز تحقیقات بیماریهای پستان



Breast Disease Research Center