

Date: 13.09.2025; 1404/06/22

Patient's Name:

Responsible Physician: Dr. Miri

Patient presentation:

55 Y/O woman known case of breast cancer in 1395:
Underwent BCT+ adjuvant chemo + XRT
Now she presented with multiple skin lesions.



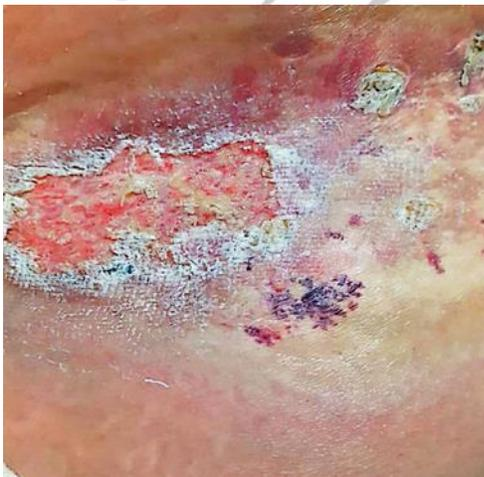

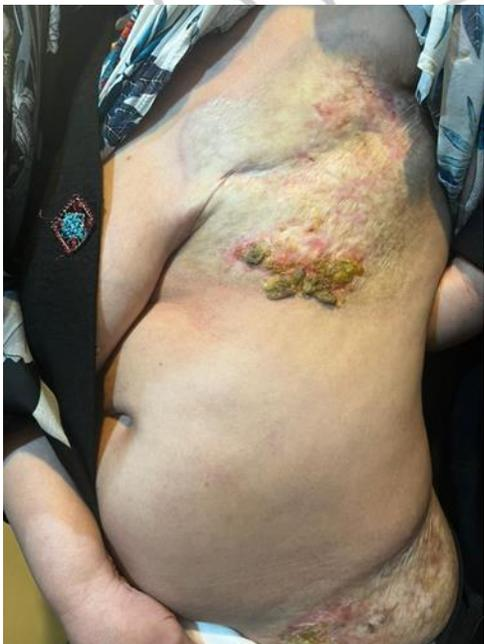

Biopsy of lesions:

DDX: bullous pemphigoid/zoster/SLE

Question:

What is the Plan?

Recommended plan:

Continue Rheumatology Dermatology treatment.

