

Date: 13.09.2025; 1404/06/22

Patient's Name:

Responsible Physician: Dr.Tavakol

Patient presentation:

41 Y/O woman with left breast cancer in 1403:

IDC G2 PR- ER- HER2:+++

Ki67 40%

Underwent Neoadjuvant chemotherapy and MRM after wards:

T: 55mm LN: 0/6

Margins: ok

And subsequently underwent XRT

1404 she presented with multiple skin lesions underwent Biopsy:

Dermal invasion of breast cancer: ER- PR- HER2+++ Ki67:18%



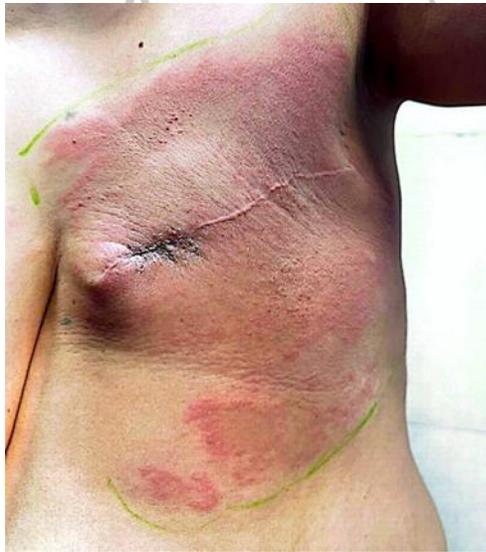

She is under TDM1 (6sessions)

After treatment:



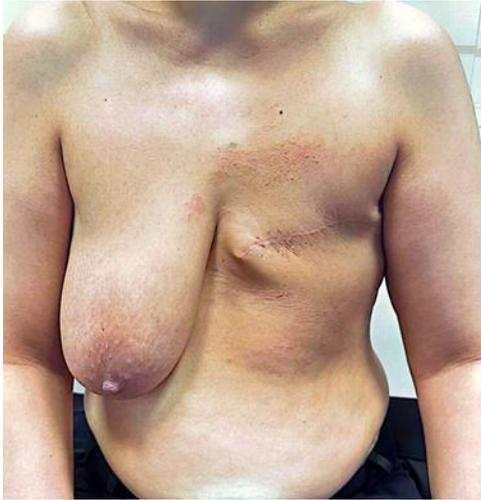

Question:
Surgical intervention?

Recommended plan:
She is not a candidate for radical surgery
Continue systemic therapy

Breast Disease Research Center