

**Date: 20.09.2025; 1404/06/29**

**Patient's Name: M.SH**

**Responsible Physician: Dr.Omranipour**

**Patient presentation:**

39 Y/O woman with right breast mass



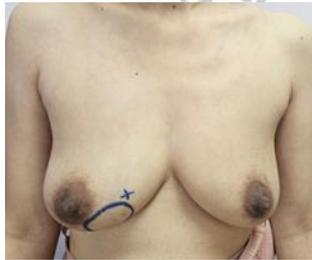

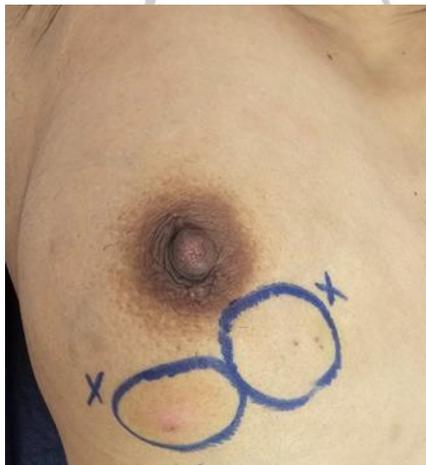

US: 24mm 4-5oc NZ +LAP

FNA: LN not involved

CNB: IDC G3 ER+ PR- HER2 2+

Ki67: 15%

FISH low positive HER2 results in ASCO/CAP 2018

She underwent marker placement:

**Report:**



**Question:**

Document review and decision making?

**Recommended plan:**

It is possible to proceed to upfront surgery or Neoadjuvant chemotherapy.  
(Discuss with patient) + Genetic testing

مركز بحوث امراض الثدي  
Breast Disease Research Center