

Date: 01.11.2025; 1404/08/10

Patient's Name: R.A

Responsible Physician: Dr. Omraniour

Patient presentation:

62 Y/O female, Rt breast, IDC, ER:90%, PR:90%, HER-2:+3, Ki67: 40-42%, 2 positive axillary node pathologically involved, 6 sessions of NACT, BCS+ALND, XRT+HRT, CEA (6.5 to 9) and Alkp and ESR raised

PET scan: uptake in appendix tip, colonoscopy and MR enterography: Neg

Question:

What should be done?

Recommended plan:

PET reviewed: the uptake was for ureter and it was physiologic.
Perform F/U



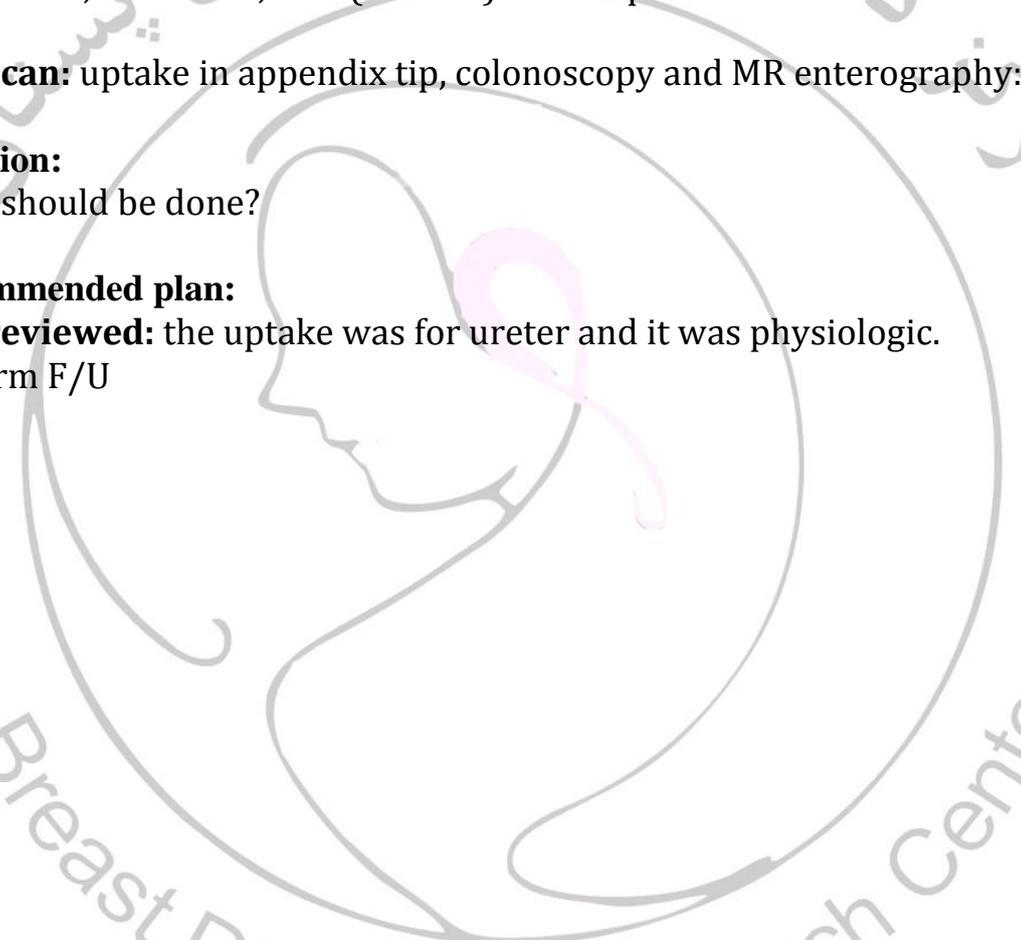

Breast Disease Research Center