

Date: 18.10.2025; 1404/07/26

Patient's Name: M.H

Responsible Physician: Professor. Miri, Dr. Ramin Shokri (General Surgery Resident)

Patient presentation:

47 Y/O female, Right breast IDC, triple negative, Ki 67:90%, 7 sessions of chemotherapy, LN with metastatic features in right axilla, infraclavicular area and supra clavicular area.

Question:

What is treatment plan?

Recommended plan:

Neck, chest, abdominopelvic CT scan.

FNA from axilla node.



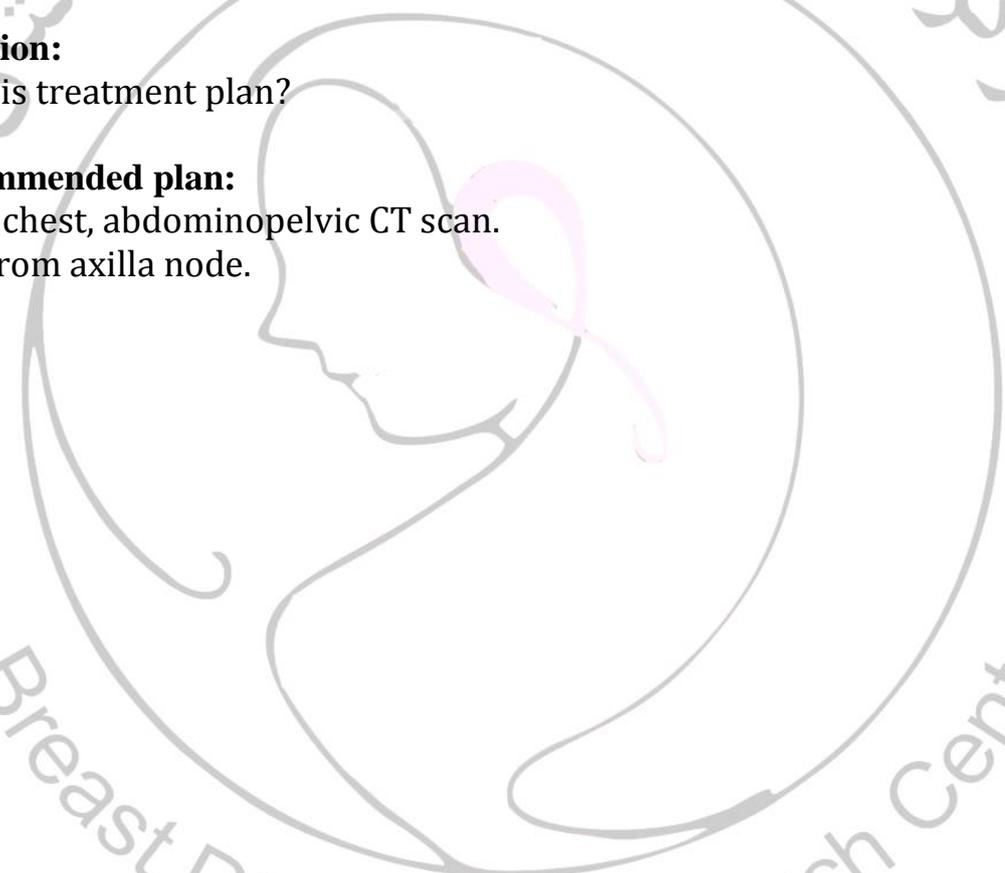

Breast Disease Research Center