

Date: 22.11.2025; 1404/09/01

Patient's Name: F.J

Responsible Physician: Dr. Aziminejadan

Patient presentation:

57 Y/O female with history of Sjögren's syndrome and DM presenting with slurred speech and balance disorder, paraneoplastic neurological panel was sent and YO was dominantly raised, MG: B0, magnification MG: asymmetry and B4c, CNB: DCIS

Question:

Is it possible to perform BCS and XRT?

Recommended plan:

MDT recommended to: 1. Perform upper endoscopy and colonoscopy, PET CT Scan, Rheumatology consult and then perform surgery.



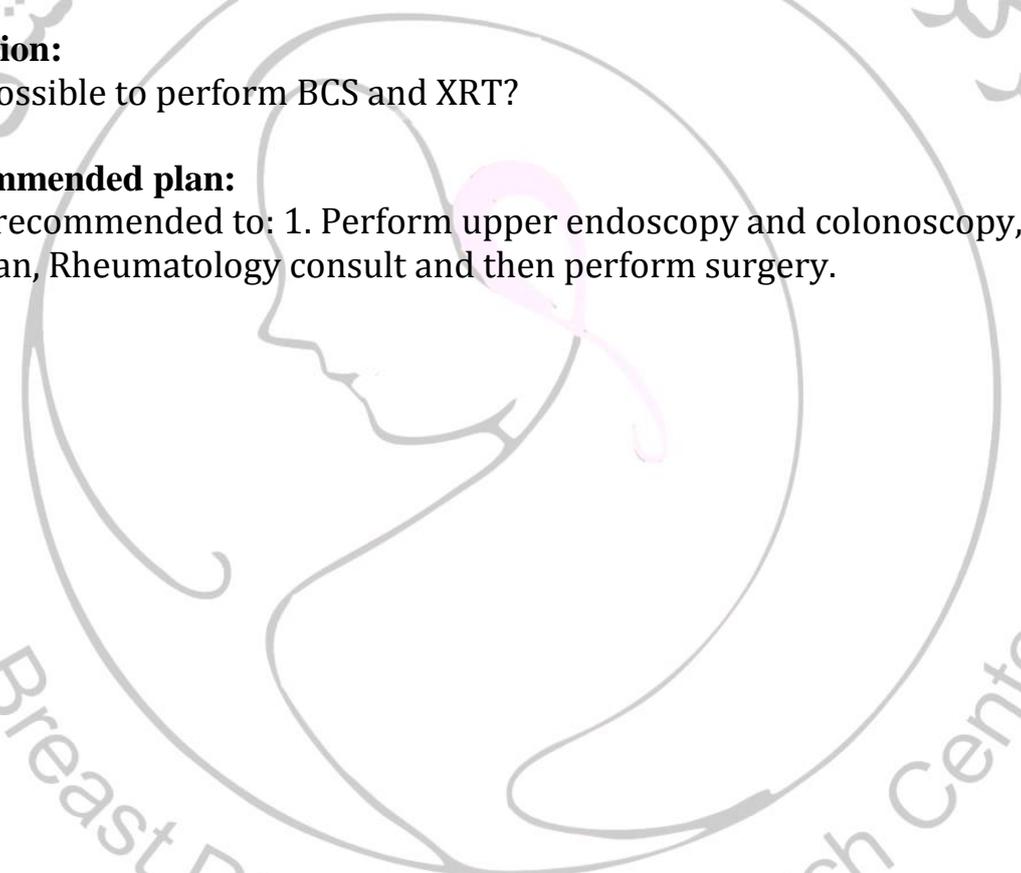

Breast Disease Research Center