

**Date: 01.11.2025; 1404/08/10**

**Patient's Name: K.M**

**Responsible Physician: Dr. Emami**

**Patient presentation:**

65 Y/O female, RT breast, IDC, ER:-, PR:-, HER-2:+3, Ki67:20%  
Multiple mets in liver, 6 sessions of chemotherapy, post NACT

**PET scan: resolved mets**



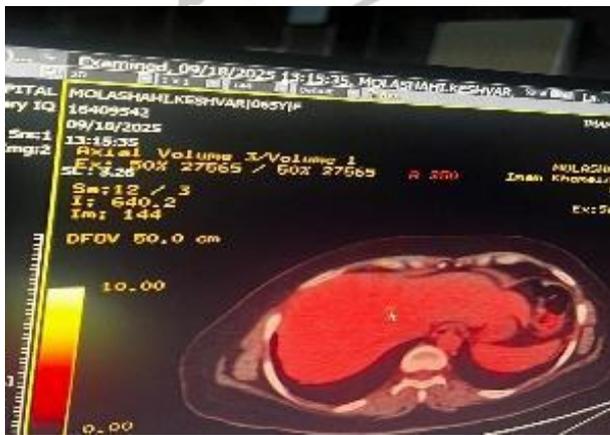

**Question:**

What should be done regarding liver metastasis?

**Recommended plan:**

Liver dynamic MRI, clinical F/U and perform U/S of breast.

Breast Disease Research Center