

**Date:** 27.12.2025; 1404/10/06

**Patient's Name:** F.A

**Responsible Physician:** Dr. Esfandbod

**Patient presentation:**

50 Y/O female with left breast cancer, 1403: BCS then XRT and letrozole,

Right breast mass, 38\*21\*9mm (B4a)

CNB: FCC

**Question:**

What is the treatment plan?

**Recommended plan:**

Review pathology and perform MG and U/S annually.



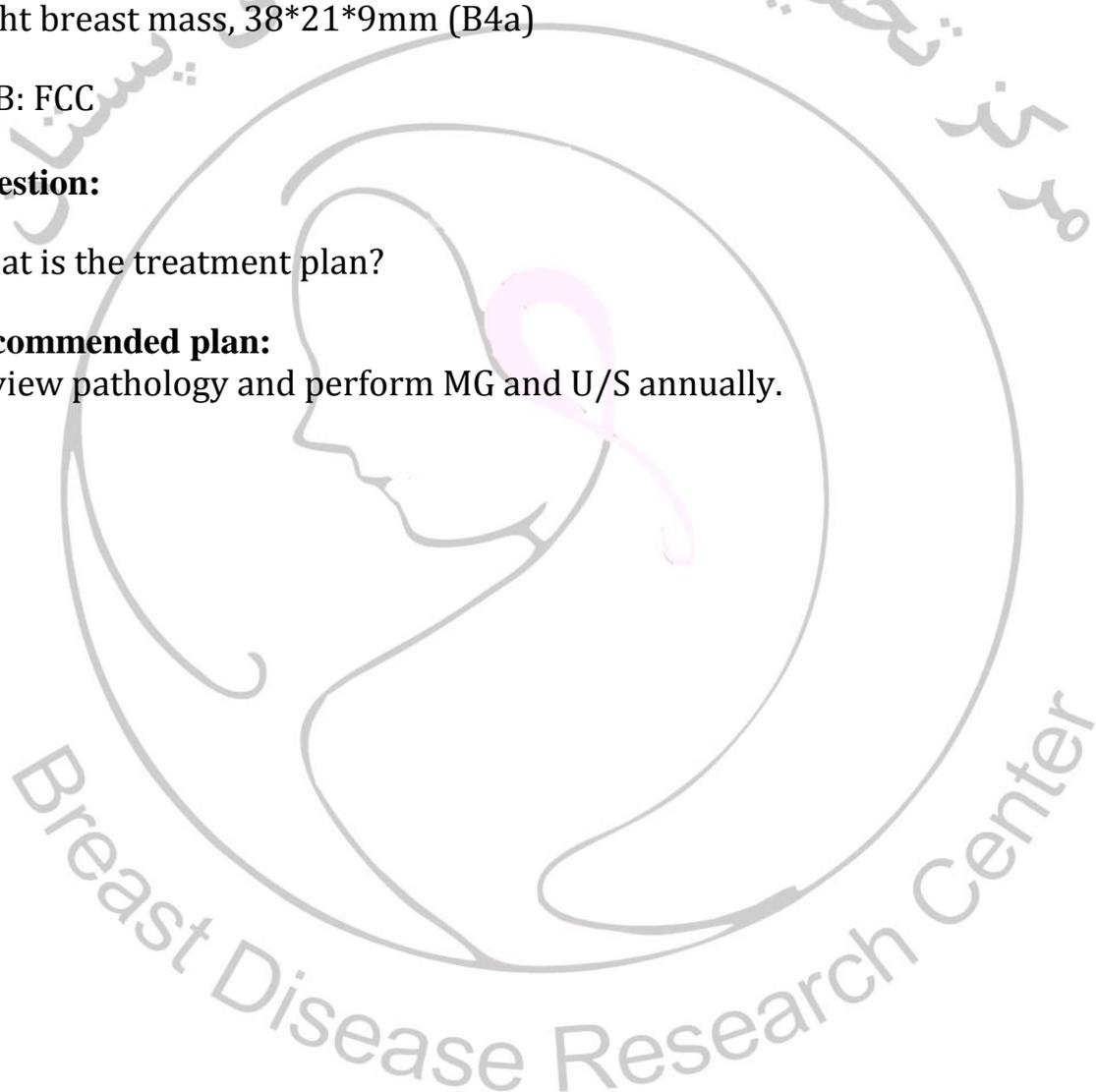

Breast Disease Research Center