

Date: 01.11.2025; 1404/08/10

Patient's Name: KH.B

Responsible Physician: Dr. Esfandbod

Patient presentation:

52 Y/O female, right breast, IDC, triple negative, NACT, mastectomy(pCR)+SLNB(7/7), anti HER-2 treatment, headache revealed brain mets

PET scan: frontal lobe and cerebellar mets which underwent lobectomy and gamma knife surgery (ER+, HER-2: neg)



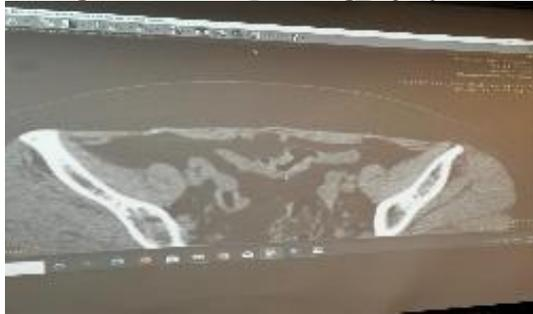

Question:

What is the next step of systemic therapy?

Recommended plan:

Suspicious colon fat stranding
Perform colonoscopy.

Breast Disease Research Center