

Date: 18.10.2025; 1404/07/26

Patient's Name: F.V

Responsible Physician: Professor. Esfandbod

Patient presentation:

32 Y/O female

Family history: + (aunt), IDC luminal B, BRCA 1: 60%, MRM(1401), CRT, brain metastasis, Gamma knife surgery, PET: Neg

Question:

Does she need oophorectomy? Should Chemotherapy regimen be changed?

Recommended plan:

Oophorectomy is recommended.

Olaparib is advised.



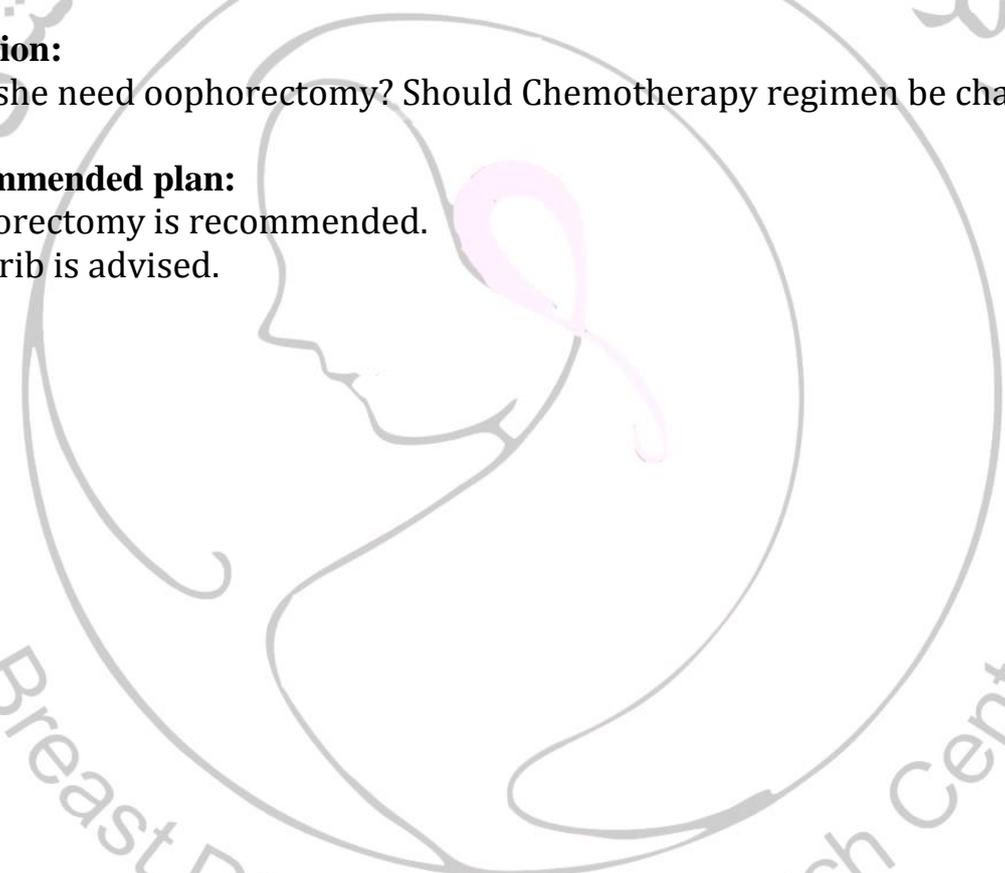

Breast Disease Research Center