

Date: 22.11.2025; 1404/09/01

Patient's Name: R.B

Responsible Physician: Dr. Aziminejadan

Patient presentation:

67 years old female, 5 years ago Hodgkin lymphoma and chemotherapy, during F/U HG pulmonary sarcoma under lobectomy and no chemoradiotherapy was performed, during F/U mass in chest wall, MG: B0, U/S: 20*13.5*16mm, CNB: undifferentiated pleomorphic sarcoma

Question:

What is treatment plan?

Recommended plan:

MDT recommended performing BCS + SLNB and tailoring treatment based on surgical specimen.



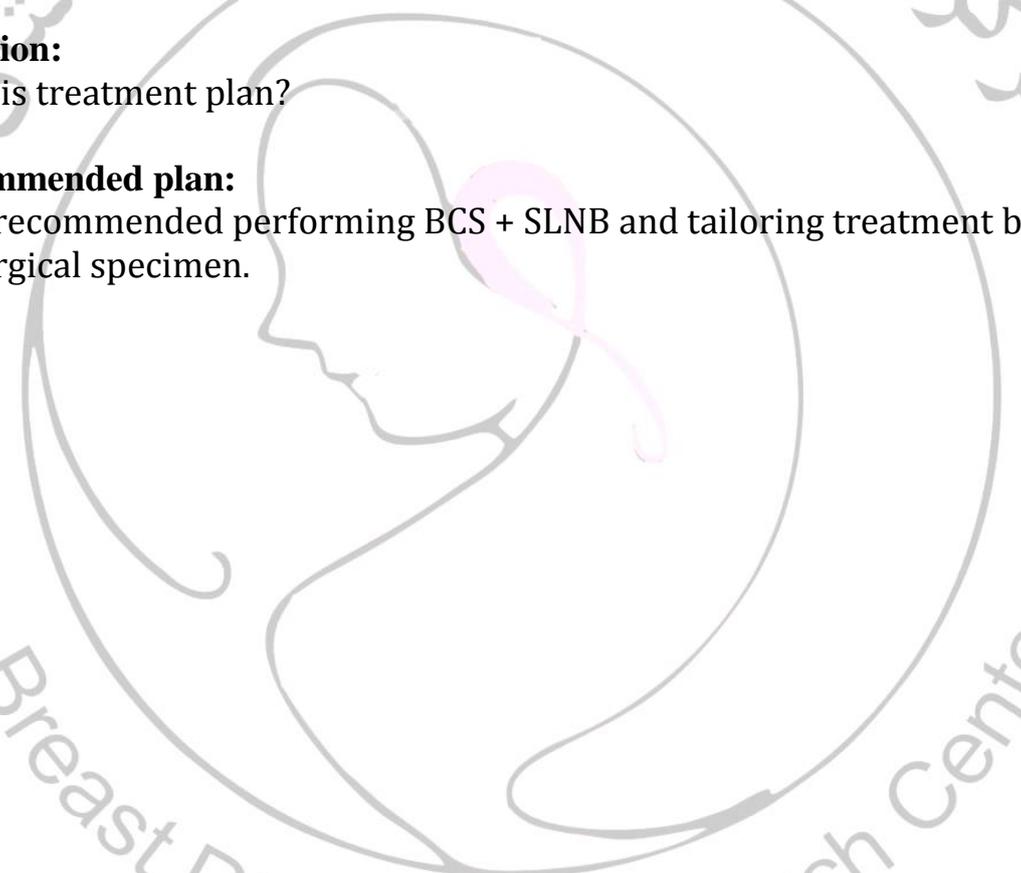

Breast Disease Research Center