

**Date:** 27.12.2025; 1404/10/06

**Patient's Name:** L.H

**Responsible Physician:** Dr. Sarkarde

**Patient presentation:**

**1402/04:**

46 Y/O female with left breast inflammatory breast cancer (ER:+, PR:-, HER-2:-, Ki67:35-40%) underwent NACT and MRM (IDC, pT:5mm, G1/3, all margins are free, treatment effect: probable response, RCB:II, fibrotic bed: 60\*50mm, cellularity :1%, LVI:+,

ALND: 8/11 with extra-nodal extension, ypT1a pN2a)

She underwent PMRT

**1404/02:**

No evidence of recurrence in right breast and left surgical bed

**1404/08:**

iso to hypo echo subcutaneous mass in the bed of left breast mastectomy

**Biopsy pathology:** infiltrating ductal carcinoma

**Previous MDT:** PET scan was recommended.



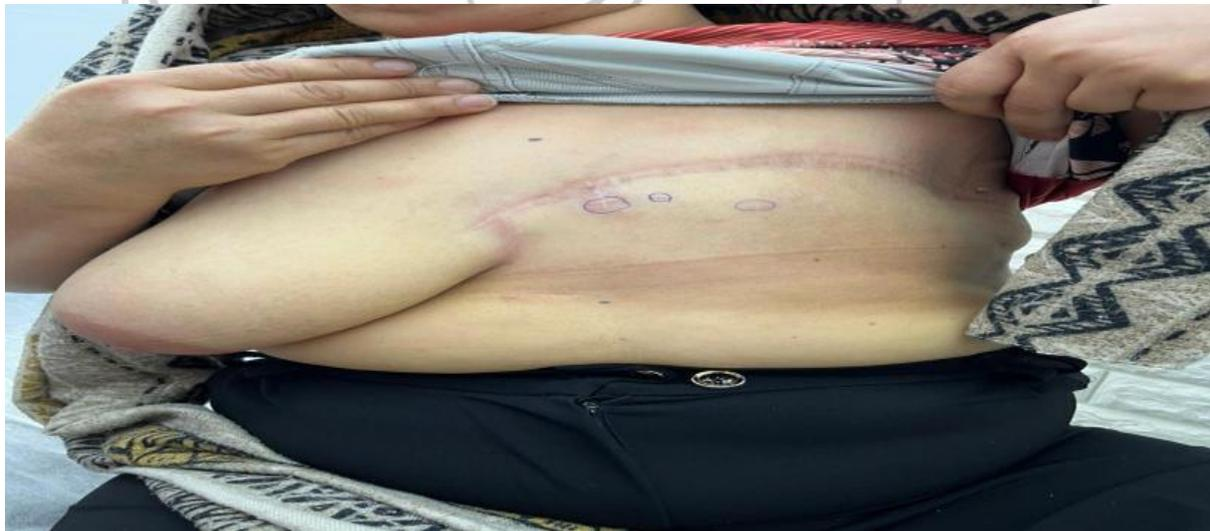

**Question:**

What is the treatment plan?

**Recommended plan:**

IHC should be evaluated for recurrence. Tamoxifen should be prescribed.