

Date: 06.12.2025; 1404/09/15

Patient's Name: A.M

Responsible Physician: Dr.Mahmoodzade

Patient presentation:

39 Y/O female, G2P1Ab0L1, Now 8 weeks pregnant U/S: left breast, 8 O'clock, 19*12mm + suspicious LN with 16*12mm thickness CNB: IDC, TNBC, Ki67:75%, Axilla FNA: Pos

Question:

What is the treatment plan? Does she have permission to terminate pregnancy?

Recommended plan:

It is recommended to perform NACT then surgery and postpone XRT after delivery.



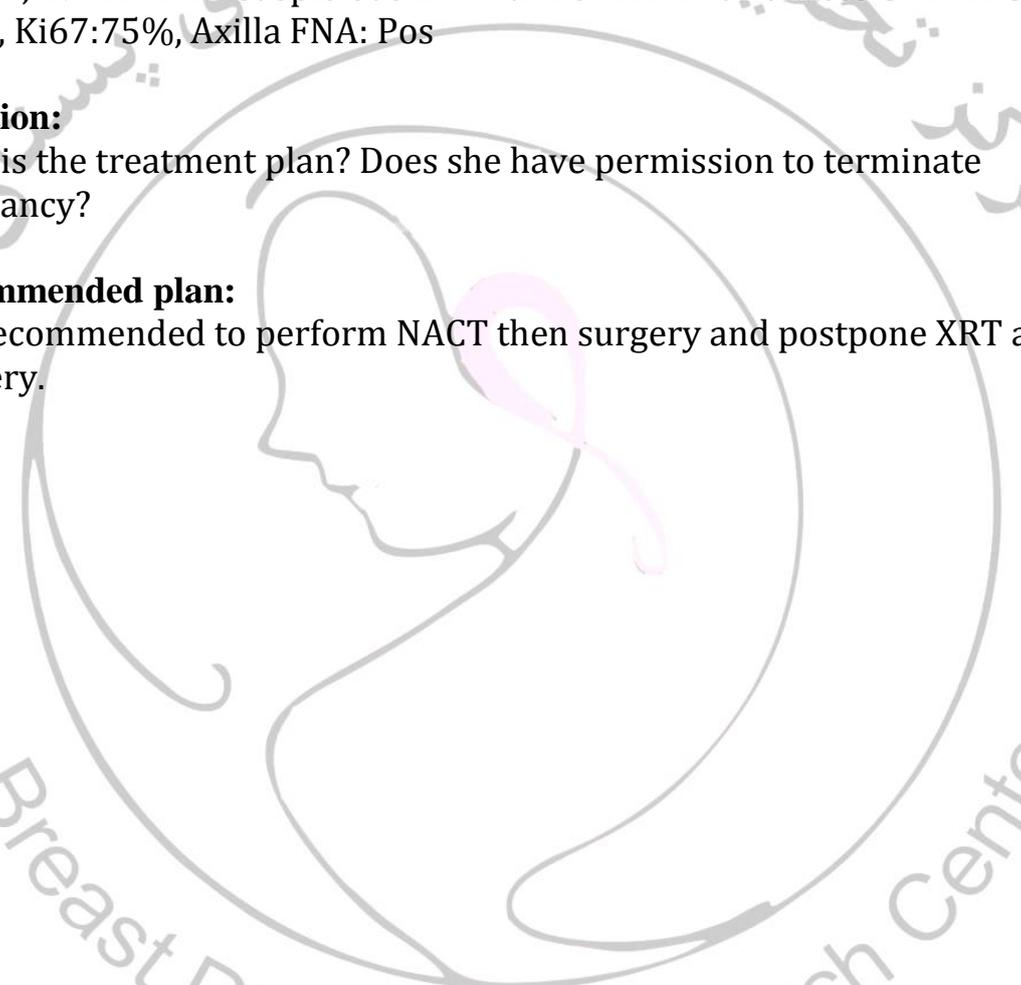

Breast Disease Research Center