

**Date: 01.11.2025; 1404/08/10**

**Patient's Name: K.KH**

**Responsible Physician: Dr. Sarkardeh**

**Patient presentation:**

59 Y/O female with right breast cancer  
IDC, Triple negative, NAC: 16 sessions

**1404/07:**

Right: 24\*11mm mass + 7.5\*3.5mm (B6)

Axillary level 1 and level III involved LN.

Left: breast: B2, axilla: involved LN.

Left cervical node suspicious

All mentioned lymph nodes FNA: involved

No bone metastasis



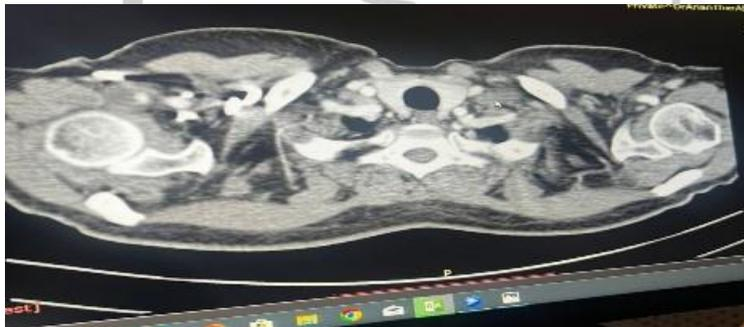

**Question:**

What is the treatment plan?

**Recommended plan:**

L5 metastasis was suspected.

IHC for left axillary node, Lt Breast and lumbosacral MRI, consult oncologist and spine surgeon.