Date: 14.12. 2024; 1403/09/24

Patient's Name: AG

Responsible Physician: Dr. Mahmoodzade

Patient presentation: 60 Y/O F with bilateral lymphadenopathy in axilla & breast lesions

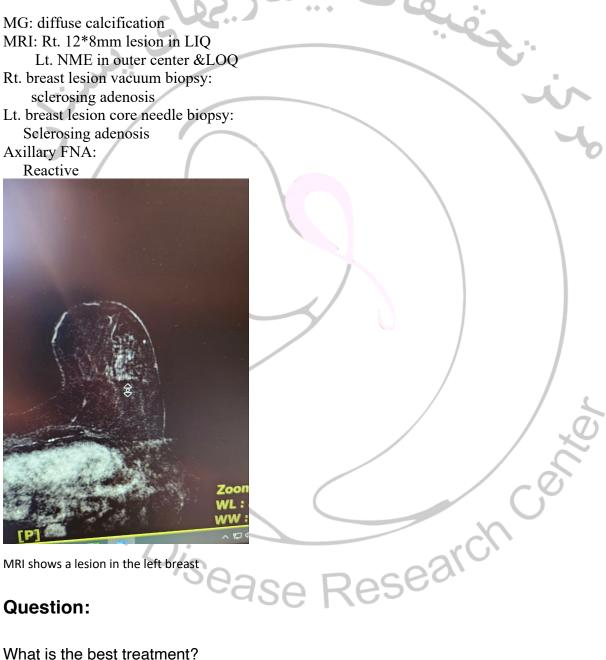

Question:

What is the best treatment?

Recommended plan: Bracketing & surgical resection of left breast lesion

