

**Date:** 07.12. 2024 ; 1403/09/17

**Patient's Name:** AP

**Responsible Physician:** Dr. Aziminezhadan

**Patient presentation:** A 35 Y/O female, 5 weeks pregnant

She was being evaluated for infertility

Breast US: suspicious Rt. Breast mass 12 o'clock

Rt. Breast CNB: Mucinous carcinoma

ER: 80%, PR: 10%, HER2: -, Ki67: 5%

MRI: (1403/8)

Rt. Breast: Upper part 27\*28\*32mm (B6)

Lt. breast: LOQ 14\*8 (B4)

Lt. breast CNB: flat epithelial atypia



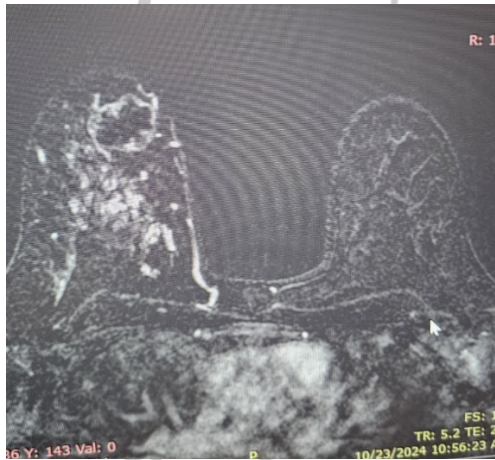

MRI shows a right breast mass

**Question:** Best advice?

**Recommended plan:**

Genetic test + SSM+ SLNB + Implant