

Date: 29.12. 2024; 1403/10/08

Patient's Name: BN

Responsible Physician: Dr. Ebrahimi

Patient Presentation:

A 34 Y/O F, presented with TNBC in her right breast

US:

26 mm. mid zone 10 o'clock

BRCA: positive

She underwent NAC and clinical complete response achieved.

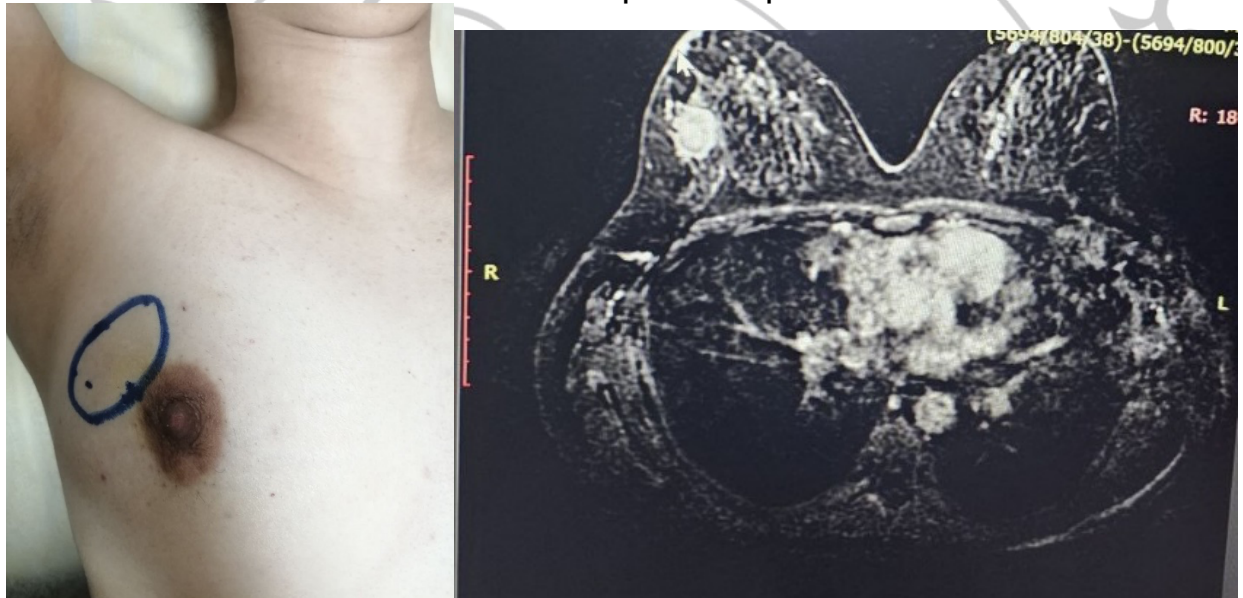

Question

Is nipple sparing mastectomy advisable?

Recommended plan: Yes