

**Date:** 15.03. 2025; 1403/12/25

**Patient's Name:** FK

**Responsible Physician:** Dr. Assarian

**Patient Presentation:**

A 43 Y/O F known case of left breast cancer  
(1399) she underwent Lt. BCS + ALND + Chemotherapy + XRT+ tamoxifen  
+ diferelin:

IDC II/III, T:25mm, Ln:5 out of 16 LNs involved

ER: +, PR: +, HER-2: -, Ki-67: 20%

(1403/7)

Erythema and nodularity appeared in her Lt. breast

She received 4 sessions of chemotherapy in another center (AC)

PET CT:

Hyperactivity in Lt breast, Lt axilla, Rt. Axilla,  
Rt. Third rib

Chest & abdominopelvic:  
no evidence of metastases



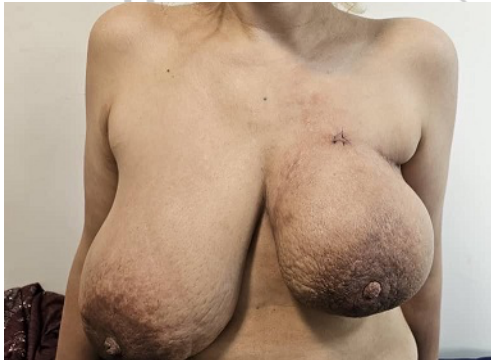

**Question:**

Best plan?

**Recommended plan:**

Tamoxifen should be changed to another one + CDK 6/4  
(AI+ Palbociclib)