

**Date:** 22.02. 2025; 1403/12/04

**Patient's Name:** SM

**Responsible Physician:** Dr. Sarkardeh

**Patient Presentation:**

A 42 Y/O F.

1402: Rt. Breast mass/ UOQ (9-1 O'clock ):

IDC II/III, LVI-, ER+, PR+, HER-2:+, Ki-67: 35%

Multiple bone metastases

She received chemotherapy +tamoxifen then exemestane + zoladex + Herceptin + xgeva

PET SCAN (1403/11):

Bone lesions without metabolic activity

Supraclavicular & infraclavicular & mediastinal lymphadenopathy



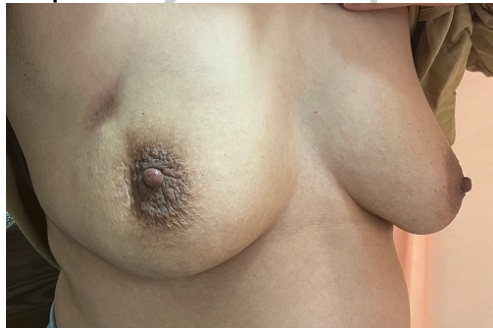

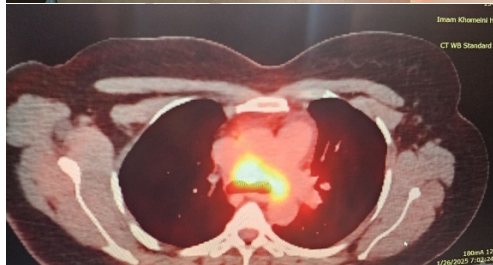

**PET SCAN shows uptake in mediastinal**

**Question:**

Next plan?

**Recommended plan:**

Bone scan to compare with previous bone scan + Systemic therapy + Surgery in case of local recurrence