

Date: 22.02. 2025; 1403/12/04

Patient's Name: ZB

Responsible Physician: Dr. Sarkardeh

Patient Presentation:

A 18 YO, with history of Lt. axillary surgery (twice: 9 days old & 2 months old) because of cavernous hemangioma

Recent axillary sonography:

Lobulated solid lesion, highly suspicious for hemangioma

MRI: cystic lesion in Lt. axilla 43*20mm



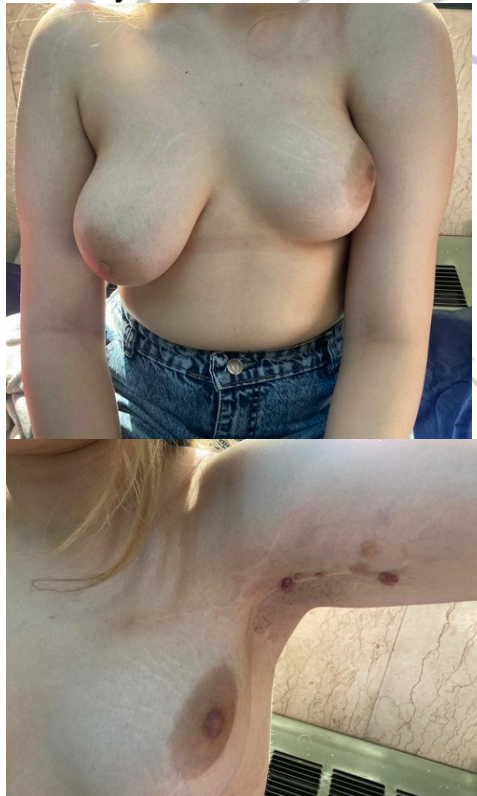

Question:

Next plan?

Recommended plan:

Scar lesion biopsy + Reconstruction with tissue expander