Date: 15.02. 2025; 1403/11/27

Patient's Name: AE

Responsible Physician: Dr. Jalaeifar

Patient Presentation:

A 36 Y/O F, (1402) Rt. Breast mass, 32mm

IDC, ER -, PR -, HER-2: +, K-i67: 20%

Axillary In: metastatic

She had spinal bone metastases and a fracture, so she underwent spinal

surgery

Pathology of the spine (T10 vertebra):

Involved by metastatic ductal carcinoma

Then she received chemotherapy (6 S) + XRT (20S) + Herceptin

PET SCAN (1403): No pathologic findings



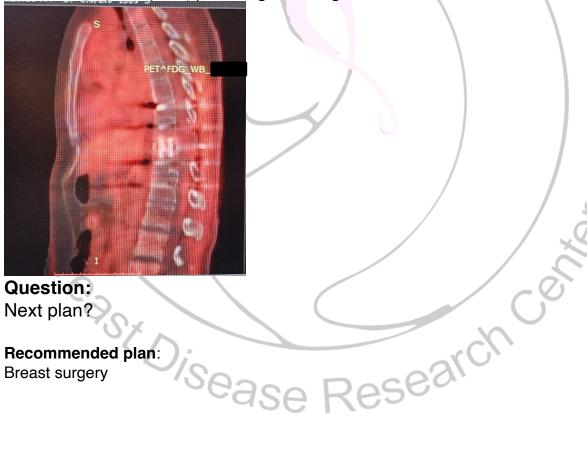

Question:

Next plan?

Recommended plan:

Breast surgery