

Date: 08.02. 2025; 1403/11/20

Patient's Name: AV

Responsible Physician: Dr. Majidnezhad

Patient Presentation:

A 50 Y/O F, right breast mass, inflammatory carcinoma + hypothyroidism
CNB:

IDC, ER: 85%, PR: 30%, HER-2: 1+, Ki-67: 12%,

Rt. Axillary involvement & liver metastases.

She received letrozole & palbociclib & zoladex.

Liver metastases vanished in the recent MRI.

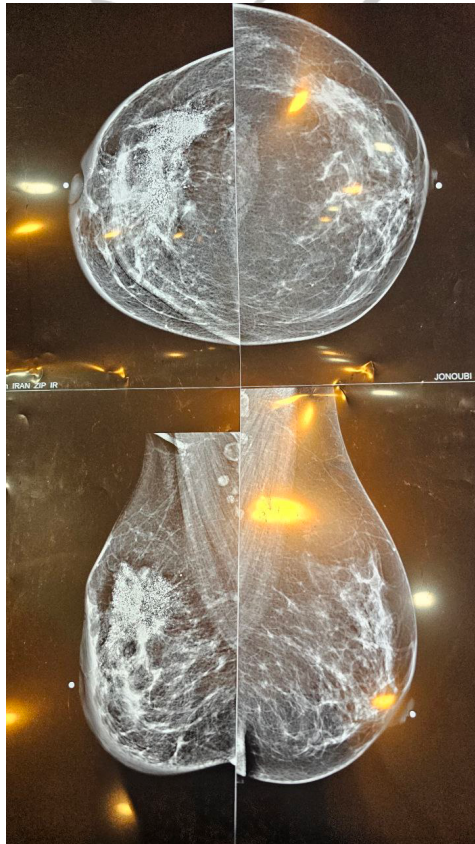

Question:

Next plan?

Recommended plan:

Breast Surgery