

Date: 01.02. 2025; 1403/11/13

Patient's Name: EF

Responsible Physician: Dr. Mohagheghi

Patient Presentation:

A 39 Y/O F

(1401): Lt breast multi-centric masses

IDC II/III, ER:100%, PR: 100%, HER-2: -,

Ki-67: 70%

She received neoadjuvant chemotherapy(5s) + Lt. MRM + Chemotherapy (12s) + XRT(3s)

Final pathology:

IDC II, T: 1 cm, LNS: 4+/13

Radiotherapy was not continued because of leucopenia

(1403):

Abdominal CT: Lytic lesions in T6, T10, L3

BONE scan:

Metastatic lytic-sclerotic lesions in the T6, T10 , L3



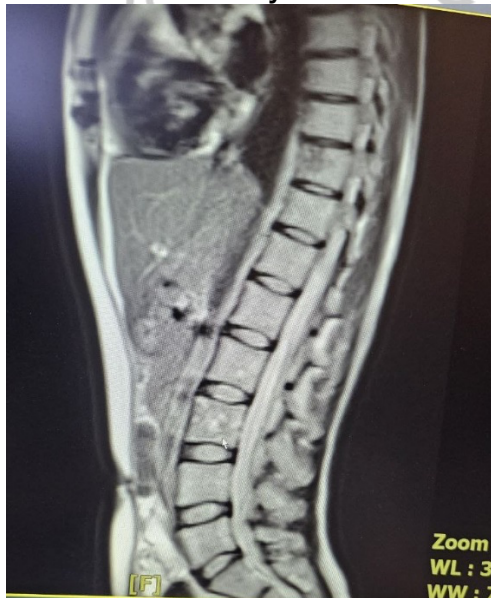

Spiral MRI shows lytic lesions in the spine.

Question:

What is the next plan?

Recommended plan:

Neurosurgery consult + Change of systemic therapy (drugs)