

Date: 12.07.2025; 1404/04/21

Patient's Name: S.H

Responsible Physician: Dr.Miri

Patient presentation:

53 Y/O woman with right breast cancer

Right axillary LN FNA: clusters of atypia

WBBS: L3 hyperactive lesion. Could be due to metastasis Underwent 18 sessions of systemic chemo

PET CT: normal



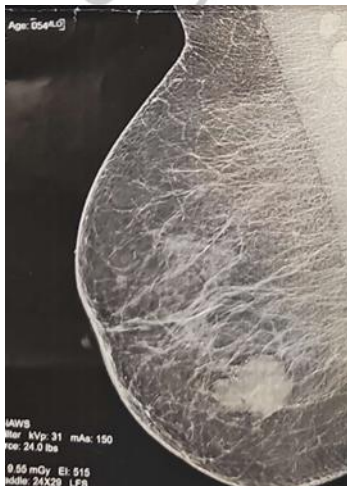

Question:

Is she a candidate for primary site surgery?

Recommended plan:

Primary site surgery is a valid option