

Date: 19.07.2025; 1404/04/28

Patient's Name: S.S

Responsible Physician: Dr. Omranipour

Patient presentation:

86 Y/O woman

Hx: thyroidectomy and dyspnea (1389 normal bronchoscopy)

1404:

Left breast cancer

Luminal B

CT scans for staging:

Pulmonary nodule 16*14 mm

Pulmonary nodule is stable since 1389

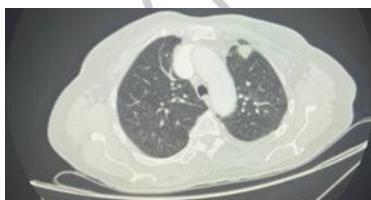

Question:

Treatment plan?

Recommended plan:

No need for bx

She is a candidate for lumpectomy